






Fall time may be a reliable discriminator between neoplastic and non-neoplastic urinary bladder lesions in dogs undergoing contrast-enhanced ultrasound: a pilot study

Carlotta Spediacci¹  | Martina Manfredi¹  | Giulia Sala¹ | Tiziana Liuti²  |
Nicolas Israeliantz²  | Davide Danilo Zani¹  | Mauro Di Giancamillo¹ |
Maurizio Longo¹ 

¹Departement of Veterinary Medicine and Animal Science (DIVAS), University of Milan, Street of University n. 6, Lodi (LO) 26900, Italy

²Royal Dick School of Veterinary Studies, University of Edinburgh, Edinburgh, Scotland, UK

Corresponding author: Carlotta Spediacci
carlotta.spediacci@unimi.it

Previous Presentation Disclosure: A part of this study was presented at National 74th Conference SISVET 2021 and at VETMEET summer camp 2019.

[Correction added on July 7, 2022, after first online publication: CRUI funding statement has been added.]

Abstract

Contrast-enhanced ultrasound (CEUS) can provide quantitative information on enhancement patterns and perfusion of lesions, based on time-intensity curves (TICs). No published studies have compared CEUS parameters in neoplastic and non-neoplastic urinary bladder lesions in dogs. The aim of the current prospective, pilot study was to quantitatively characterize the CEUS pattern of neoplastic and non-neoplastic urinary bladder lesions in dogs, assessing the influence of contrast arrival time (CAT) on the final appearance of the curves. Fourteen dogs with cyto-histopathological diagnoses were included (seven malignant and seven inflammatory lesions). B-mode ultrasound was performed followed by CEUS examination after an intravenous bolus injection of 0.04 mL/kg of contrast medium, and TICs were elaborated by dedicated software. Receiver operating characteristic curves (ROC) for each TIC parameter were obtained. Neoplastic lesions had subjectively shorter rise time (RT), time to peak (TTP) and fall time (FT) than inflammatory lesions. Based on ROC curve analyses, fall time ≥ 10.49 s was the most reliable parameter for diagnosing non-neoplastic disease in this small sample of dogs (area under the curve [AUC] 0.75, sensitivity 83.33%, specificity 66.67%). No difference was found between ROCs calculated for each parameter of TICs by adding or removing CAT. Results of the current study provide background for future, larger scale studies evaluating use of a CEUS FT threshold of 10.49 s as a possible discriminator for urinary bladder neoplastic lesions in dogs.

KEYWORDS

Canine, Neoplasia, Polypoid cystitis, Bladder Disease, Quantitative CEUS

List of abbreviations: AUC, Area under the curve; CAT, Contrast arrival time; CEUS, Contrast-enhanced ultrasound; CT, Computed Tomography; ECVDI, European College of Veterinary Diagnostic Imaging; FIG, Figure; FT, Fall Time; MHz, Megahertz; mTT, Mean transit time; ROC, Receiver operating Curves; ROI, Region of interest; RT, Rise time; s, Seconds; SI, Maximum signal intensity; SD, Standard deviation; TIC, Time-intensity curve; TTP, Time to peak; UCC, Urothelial cell carcinoma; US, Ultrasound; WHWT, West Highland White Terrier.

This is an open access article under the terms of the [Creative Commons Attribution](https://creativecommons.org/licenses/by/4.0/) License, which permits use, distribution and reproduction in any medium, provided the original work is properly cited.

© 2022 The Authors. *Veterinary Radiology & Ultrasound* published by Wiley Periodicals LLC on behalf of American College of Veterinary Radiology.

1 | INTRODUCTION

Urinary bladder neoplasms account for approximately 1–2% of all malignant tumors in dogs.¹ Epithelial tumors are the most common, representing approximately 97% of all malignant neoplasms, including urothelial cell carcinoma (UCC), followed by squamous cell carcinoma and adenocarcinoma.² Other less common neoplasms of non-epithelial origins are leiomyoma, leiomyosarcoma, fibroma, hemangioma, hemangiosarcoma, and lymphoma.^{3–5} The urinary bladder is also frequently affected by non-neoplastic pathologies, such as urolithiasis and cystitis.^{6,7} Common clinical signs include hematuria, stranguria, and other forms of dysuria. Additionally, in dogs affected by neoplastic conditions, lameness, weight loss, and lethargy are rarely reported.⁵ Diagnostic ultrasonography (US) is a standard diagnostic imaging test for dogs with suspected urinary bladder neoplasia. This is due to its ease of use, low cost, and excellent real-time contrast resolution.⁸ Demhiwall et al. described thickening of the bladder wall as the most common US finding in inflammatory diseases of the urinary tract. Similar findings were also observed by other authors.^{9,10} Polypoid cystitis in particular, with mass-like mucosal proliferation and severe diffuse bladder wall thickening, may present overlapping characteristics with urinary neoplasia. On US, UCC is characterized by an intramural infiltration with high vascularization, and most frequently affect the bladder trigone.^{9,11–14} Urinary bladder polyps may show similar characteristics, with pedunculated mural masses often multifocal in distribution.^{15,16} Moreover, US shows low specificity in differentiating between benign and malignant bladder lesions.¹⁷ Definitive diagnosis for urinary neoplasms in dogs require invasive tests such as transcutaneous fine-needle aspiration, cystotomy, cystoscopy-guided biopsies, or traumatic catheterization. Furthermore, transcutaneous procedures are discouraged due to the risk of tumor seeding.^{5,18}

A quantitative, ultrasonographic method for discriminating neoplastic versus non-neoplastic urinary bladder masses would therefore be helpful for improving prognosis and treatment planning in affected patients. Previous studies in dogs have described the use of CEUS for the detection of splenic and hepatic malignancies in pets. However, both quantitative and qualitative analyses of CEUS of the lower urinary tract are poorly described in veterinary medicine, with a recent study focusing on UCC in a limited cohort of canine patients.³⁰ The authors described a vivid enhancement of the neoplasms, with rapid wash-in and a slower wash-out phase, with loss of wall layering. In human medicine, the extent of angiogenesis in malignant neoplasms of the urinary bladder has been reported to be associated with tumor growth and metastasis formation and CEUS is considered useful for the diagnosis of urinary bladder neoplasia.^{19–23} The differentiation of neoplastic and non-neoplastic lesions of urinary bladder might be performed quantifying the CEUS pattern derived from time-intensity curves (TICs).²⁷ A thorough evaluation of both the urinary bladder layers and tumoral angiogenesis is essential to establish the degree of aggressiveness of the urinary bladder neoplasms and thus to define an accurate prognosis.³⁹ The close analogy between canine and human urothelial cell carcinoma has been demonstrated in numerous studies, making the dog an animal model for studying this disease.⁴⁰

The use of CEUS may represent an important ancillary technique in daily practice, particularly in the case of challenging bioptic procedures. These contrast agents consist of gas microbubbles encapsulated by a shell of different compositions.²³ The gas core makes the microbubbles highly echogenic such that each bubble can be ultrasonographically detectable.²⁴ Most US contrast agents do not diffuse across the endothelium and therefore remain strictly within the vasculature and microvasculature, allowing accurate assessment of vascular perfusion.^{1,28} Following this, the gas content of the contrast agent is eliminated through the lungs, which represents a safe route of clearance, with short-time adverse events occurring in only 0.2% of dogs and cats.^{25–26} The CEUS TIC is a quantitative analysis made using perfusion software, which analyzes the temporal sequence of images by measuring the change in pixel intensity in the region of interest (ROI). The signal intensity of each pixel over time is evaluated within the ROI. The final result of this process is a Gaussian curve that quantitatively describes the wash-in and wash-out phases of enhancement.^{2–4;19;29;31} The most important quantitative parameters to be considered are the time to peak (TTP), which measures the time from contrast injection to maximum signal intensity (SI); rise time (RT), from the increase of contrast enhancement to SI; Fall Time (FT), indicating the time that the signal takes to return from the peak enhancement to the baseline level; and mean transit time (mTT), which is defined as the total flow time of the contrast agent in the selected tissue (VueBox Quantification Toolbox, Instruction for use, Copyright 2019 Bracco Suisse SA).^{21,29–31} Another important parameter is the contrast arrival time (CAT), which indicates the time before the appearance of the first microbubble in the selected ROI. The CAT, which represents the first part of the curve, might be automatically removed by the software.²⁹

Based on our review of the literature, there were no published studies comparing quantitative CEUS perfusion parameters between neoplastic and non-neoplastic lesions of the urinary bladder in dogs. This study therefore aimed to quantitatively characterize neoplastic and non-neoplastic lesions of the urinary bladder in dogs on CEUS, assessing the influence of CAT on the final appearance of the curves. We firstly hypothesized that CEUS TIC measures previously used for humans with urinary bladder neoplasia would be feasible for use in dogs and that a cut-off value for some of these measures could be identified for predicting neoplasia versus non-neoplasia in dogs. The second hypothesis was that CAT would represent a highly variable parameter between canine patients of different body conformation, and that this might influence the TIC when not excluded from analyses.

2 | MATERIAL AND METHODS

2.1 | Experimental design and subject selection criteria

This was a prospective pilot study. Procedures were approved by the Veterinary Ethics and Welfare Committee of the Royal School of Veterinary Studies of the University of Edinburgh (VERC approval 131.17).

Informed owner consent was also obtained before enrollment of the dogs in the study. Dogs presenting to the Hospital for Small Animals at the University of Edinburgh between March 2018 and September 2019 for further investigation of lower urinary tract signs with urinary bladder changes visible on US were considered. Cases with ultrasonographic diagnosis of urinary bladder mural lesion in which a definitive diagnosis was reached based on histopathology, cytopathology, or microbiology were included. Dogs were excluded from the study if there was evidence of underlying heart disease or if excessive stress was induced by the procedure. All decisions regarding participant inclusion or exclusion criteria were made by an ECVDI-certified veterinary radiologist (TL). The following clinical data were recorded for each dog by a third-year ECVDI resident (ML): breed, sex, age, weight, and clinical signs. Dogs were divided into three categories according to weight: small (1–10 kg), medium (11–30 kg), and large (>30 kg).

2.2 | Image acquisition techniques

All CT examinations were performed by the ECVDI third-year resident (ML) under the supervision of the ECVDI-certified veterinary radiologist (TL). Both were aware of signalment and clinical signs of the patients. All dogs also underwent a standardized B-mode US examination of the lower urinary tract (Esaote MyLab Twice, Genova, Italy) using multi-frequency (10–19 MHz) linear (LA435) and micro convex (SC3123) electronic array probes. All dogs were sedated and placed in right lateral recumbency. A small area in the caudal abdomen was clipped to avoid artifacts originating from the hair-coat. The probe was placed in the long axis just cranial to the pelvic inlet and perpendicular to the skin within the ventral midline in females and on the side of the prepuce in males. A layer of gel was applied between the probe and the skin of the patient to obtain good contact with the transducer. The focal point was placed on the urinary bladder wall. For each examination, the presence or absence of lesions, distribution, echotexture, bladder wall thickening, presence of urolithiasis, or urinary sediment were recorded.

Following the B-mode study, a contrast-enhanced ultrasound (CEUS) examination was performed using a contrast-tuned imaging module (CnTI™, Contrast Tuned Imaging Technology). CEUS was performed using an electronic array probe with a contrast agent capability (SC3123). The lowest gain was set in order to highlight the contrast within the ROI.

A low mechanical index was used and selective placement of the focal zones to maximize the harmonic signal while minimizing the destruction of the contrast media were performed. The mechanical index was 0.3, and only one focal zone was analyzed, which was placed on the urinary bladder wall. The position of the patient and operators were not modified.

The contrast agent (sulfur-hexafluoride echo-signal enhancer, SonoVue®, Bracco Imaging, Milan, Italy) was administered manually in a rapid single bolus at a dosage of 0.04 mL/kg via injection into a direct access port connected to the IV catheter (20–22 G) placed in the cephalic vein. Each bolus was followed by a flush consisting of 2 mL of saline solution (0.9%).

The occurrence of adverse events was evaluated and recorded by a single observer (NI). Potential systemic side effects were monitored during sedation; cardiovascular and pulmonary parameters were monitored and reported in the anaesthesia report; any unpredictable changes were reported.

2.3 | Image analyses

After administration of CEUS, for each dog a qualitative evaluation was performed by assessing the type of enhancement, that was defined as mild, moderate or marked and homogeneous or heterogeneous (Fig. 6), in agreement among the three observers who were blinded to final diagnosis (ML, TL, NI).

During each examination, a 2-min digital video clip was recorded from the time of contrast injection. All raw data were stored in a local picture archiving and communication system and subsequently analyzed by three blinded observers (ML, TL, NI). Results with the highest Quality of Fit of the curves for each patient were recorded. Post-processing quantitative analysis of the video clips was performed using image-analysis software (Vue Box®, Bracco Imaging, Milan, Italy). For each dog, a ROI was drawn at the center of the lesion of interest. The ROI was drawn individually for each patient, selecting the smaller size and the most representative shape to avoid the inclusion of non-representative peripheral tissues (Fig. 7).

Furthermore, for each ROI, a TIC perfusion model was elaborated by extrapolating the following data: SI, TTP, RT mTT, and FT. Each parameter was plotted in an Excel file sheet; afterward, each value was added to the CAT and also reported in the Excel file (Microsoft Excel 365, 2020 16.43 [20110804]).

2.4 | Statistical Analyses

All statistical analyses were performed by a clinical statistician (GS) using dedicated software (SPSS 26.0, Mac IBM, Armonk, USA). Because of the small sample, data were analyzed by using descriptive rather than inferential statistics. Descriptive statistics were produced, and continuous variables were expressed as mean \pm standard deviation (SD), while categorical variables were expressed as frequencies and percentages with 95% confidence intervals.

Power analysis was performed with the G-power software using an alpha-error of 0.05 and a sample effect of 0.5.

Receiver operating characteristic (ROC) curve was performed for each CEUS parameter (SI, TTP, RT mTT, and FT with and without CAT). The ROC was built to establish the optimal cut-off value associated with neoplastic or non-neoplastic lesions. The optimal cut-off point was chosen using the Youden index, where sensitivity and specificity were maximized, and equal weight was given to false-positive and false-negative results. The calculated cut-off values were used to calculate sensitivity and specificity. Additionally, the area under the curve (AUC) and 95% confidence intervals (CI) were calculated and used as indicators of the accuracy of the parameters.³³ Interpretation of AUC was based on the following scoring system: 1.0 perfect test, 0.99–0.90

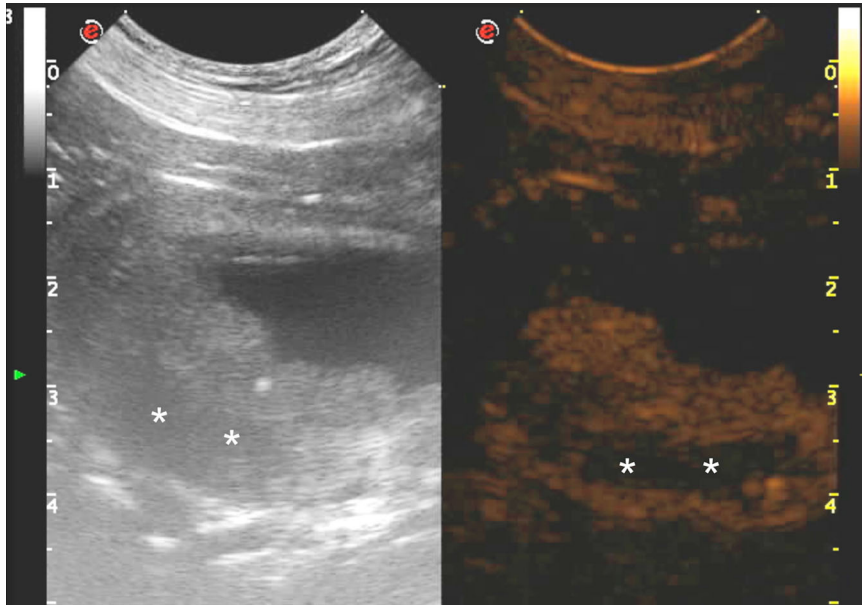

FIGURE 1 Contrast-enhanced ultrasound images obtained with a multi-frequency (10–19 MHz) microconvex electronic array probe with a mechanical index of 0.3 from a dog with a neoplastic urinary bladder lesion. A: Long axis standard B-mode sonogram of the urinary bladder showing a large inhomogeneous and poorly marginated mass occupying most of the lumen with multifocal hypoechoic areas (*). B: Long axis contrast-enhanced ultrasound (CEUS) sonogram of the urinary bladder of the same lesion showing marked and heterogeneous enhancement [Color figure can be viewed at wileyonlinelibrary.com]

excellent test, 0.89–0.80 good test, 0.79–0.70 fair test, 0.69–0.51 poor test, and 0.50 or lower fail.³³

3 | RESULTS

Fourteen canine patients of different sexes, weights, and breeds met the inclusion criteria. Ten were female and four were male; the mean weight was 15.3 ± 9.4 kg, and the mean age was 8.5 ± 3.5 years. Two dogs were classified as large, three as small, and nine as medium size. Represented breeds were one of the following: cattle dogs, Chinese crested, Labrador Retriever, Lakeland Terrier, mixed breed, Norfolk Terrier, Podenco Canario, Schnauzer, Scottish Terrier, West Highland White Terrier, Weimaraner, Border Collie, and two Cocker Spaniels. The recorded clinical signs were hematuria, pollakiuria, and stranguria, and nocturia, and urinary incontinence in one case. In the neoplastic group, the definitive diagnosis was always obtained on the basis of a positive cytological examination performed by traumatic catheterization. In the non-neoplastic group, diagnosis was performed by cystoscopy guided biopsy in one case (polypoid cystitis), traumatic catheterization in one case (dysplasia of epithelial cell), and in five cases the final diagnosis was made on the basis of cystocentesis and microbiological cultural examination.

Inflammatory lesions not cytologically-histologically confirmed were clinically monitored with a complete resolution of the clinical signs and a normal one month follow up ultrasound.

Histological and cytological analysis revealed seven neoplastic lesions (UCC) and seven inflammatory diseases (one dysplasia of epithelial cell, one polypoid cystitis, four bacterial cystitis, and one cystolithiasis). In both the neoplastic and non-neoplastic groups, five dogs were female and two were male. B-mode US findings of neoplastic lesions were irregular thickening of the bladder wall with loss of normal layering and pedunculated round-shaped masses, sometimes mineralized, located at the level of the urinary bladder trigone. US B-mode

of dogs with non-neoplastic conditions showed generalized thickening of the bladder wall, polypoid masses, and in one case, hydroureter, hydronephrosis, and cystolithiasis were also detected. In all cases, the normal portion of the urinary bladder wall was identified as two parallel hyperechoic thin layers and a hypoechoic interposed layer that corresponded to the muscular layer.

Qualitative analysis of CEUS in neoplastic lesions showed moderate (4 of 7) to marked (3 of 7) and heterogeneous enhancement (7 of 7), with the presence of multiple non-enhancing central areas likely compatible with necrosis. In two dogs of the neoplastic group only irregular thickening of the wall bladder was visible (Fig. 1). In these cases, assessing the CEUS pattern was challenging, given the ill-defined margins of the lesion. In non-neoplastic lesions, a mild (4 of 7) to moderate (1 of 7) and homogeneous (5 of 7) CEUS pattern was visible, with two cases showing mild thickening of the urinary bladder wall and absent enhancement (Fig. 2).

Contrast arrival time was highly variable between individuals, ranging between 2–29.5 s. The mean value of CAT in small dogs was 8 s, in medium-sized dogs was 10.16 s, and in large dogs was 17.3 s (Table 3).

Statistical comparison between the groups was not performed due to small sample sizes, but descriptive analyses of the quantitative parameters displayed neoplastic lesions with subjectively shorter RT, TTP, FT and longer mTT compared to inflammatory lesions (Fig. 3) (Table 1). From the analysis of the ROC curves (Table 2), $FT \geq 10.49$ s proved to be the most accurate parameter in diagnosing non-neoplastic disease (AUC 0.75, sensitivity 83.33%, specificity 66.67%). Moreover, $RT \geq 6.75$ s and $TTP \geq 9.94$ s were both indicative of a non-neoplastic etiology (Fig. 5) (AUC 0.595, sensitivity 66.67%, specificity 71.43%). The AUC tested for the remaining parameters failed to differentiate between neoplastic and non-neoplastic lesions (Table 2). No difference was found between the ROC analysis for each parameter by adding or removing CAT. Only the values without CAT were considered as relevant and reported in table 1 and 2. No immediate or delayed adverse reaction was detected during the examination.

FIGURE 2 Contrast enhanced ultrasound images obtained with a multi-frequency (10-19 MHz) microconvex electronic array probe with a mechanical index of 0.3 from a dog with a non-neoplastic urinary bladder lesion. A: Long-axis standard B-mode sonogram of urinary bladder showing two pedunculated lesions (arrows) extending into the bladder lumen, confirmed to be polypoid cystitis. B: Long-axis contrast-enhanced ultrasound (CEUS) sonogram of the urinary bladder of the same lesion showing moderate and homogenous enhancement [Color figure can be viewed at wileyonlinelibrary.com]

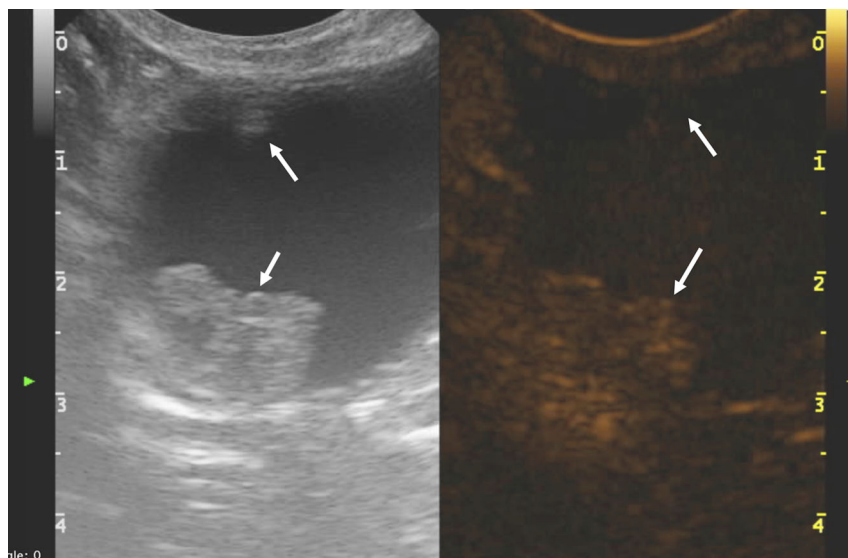

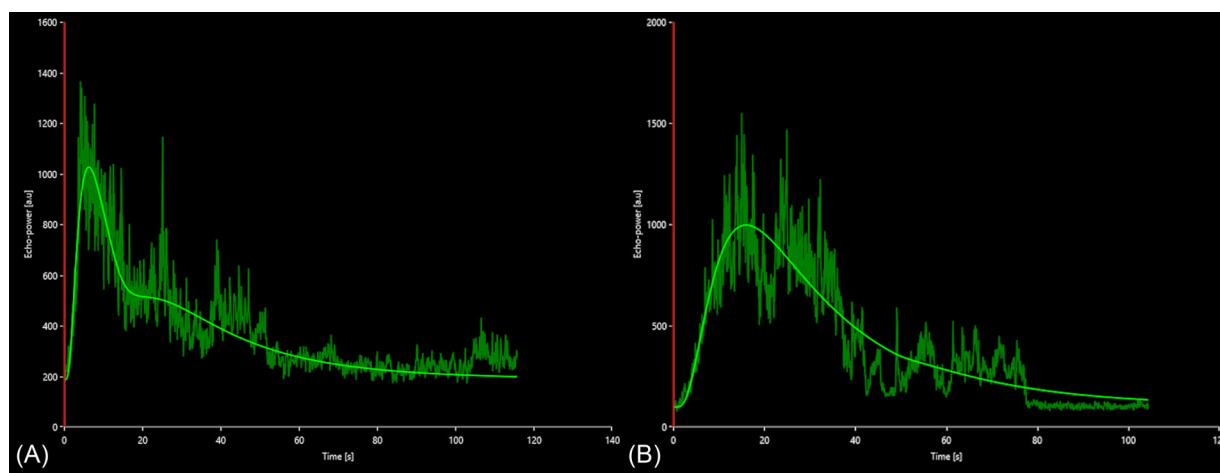

FIGURE 3 Quantitative CEUS analyses performed with VueBox. TIC is created from the ROI positioned in the lesions of two representative dogs, with a neoplastic-lesion (A) and a non-neoplastic lesion (B). Neoplastic lesion (A) shows a subjectively shorter TTP and RT, higher SI, and a more rapid FT compared with non-neoplastic disease (B) [Color figure can be viewed at wileyonlinelibrary.com]

TABLE 1 Statistical descriptive analysis of each contrast enhanced ultrasonographic parameter for neoplastic and non-neoplastic urinary bladder conditions in 14 dogs

Neoplastic Lesion (n = 7)					
	SI (a.u)	RT-s	mTT-s	TTP-s	FT-s
Mean	431.4	7.2	86.7	9.6	10.7
SD	781.7	6.4	114.4	7.3	4.3
Median	144.5	4.9	34.1	7.3	10.1
P25	21.4	3.6	25.4	4.8	8.9
P75	332.0	9.8	88.5	15.7	11.9
Non-neoplastic Lesion (n = 7)					
	SI (a.u.)	RT-s	mTT-s	TTP-s	FT-s
Mean	118.8267	9.023333	65.48333	12.41667	22.245
SD	126.1924	5.908227	55.48983	7.449429	18.47987
Median	79.9	8.225	44.925	12.5	16.635
P25	19.09	4.9	24.49	7.08	10.49
P75	174.39	14.1	89.64	20.18	31.62

Abbreviation: a.u., arbitrary unit; SI, signal intensity; RT, rise time; mTT, mean transit time; s, seconds; TTP, time to peak; FT, fall time; SD, standard deviation

TABLE 2 Summary results of receiver operating curve analyses for each contrast enhanced ultrasonographic parameter in 14 dogs with neoplastic and non-neoplastic urinary bladder disease

	Best cut-off	Sensitivity	Specificity	Classified	AUC
SI-a.u.	≥ 53.85 s	16.67%	85.71%	53.85%	0.333
RT-s	≥ 6.75	66.67%	71.43%	62.23%	0.595
mTT-s	≥ 40.83	66.67%	57.14%	61.54%	0.523
TTP-s	≥ 9.94	66.67%	71.43%	69.23%	0.595
FT-s	≥ 10.49	83.33%	66.67%	75.00%	0.750
	Best cut-off	Sensitivity	Specificity	Classified	AUC
PE-r	≥ 53.85 s	16.67%	85.71%	53.85%	0.333
RT-s	≥ 6.75	66.67%	71.43%	62.23%	0.595
mTT-s	≥ 40.83	66.67%	57.14%	61.54%	0.523
TTP-s	≥ 9.94	66.67%	71.43%	69.23%	0.595
FT-s	≥ 10.49	83.33%	66.67%	75.00%	0.750
RT-s+CAT	≥ 18.9	66.67%	71.43%	69.23%	0.642
mTT-s+CAT	≥ 45.63	66.67%	57.14%	61.54%	0.547
TTP-s+CAT	≥ 25.2	66.67%	71.43%	69.23%	0.619
FT-s+CAT	≥ 29.5	66.67%	83.33%	75%	0.722

Abbreviation: AUC, area under the curve; a.u., arbitrary unit; RSI, signal intensity; RT, rise time; mTT, mean transit time; s, seconds; TTP, time to peak; FT, fall time

TABLE 3 Statistical descriptive analysis of contrast arrival time for each dog size group

Size	Mean CAT	SD	Median	P25	P75
Large (n = 2)	17.3	13.8	17.3	7.5	27.1
Medium (n = 9)	10.2	8.5	8.05	5.05	11.8
Small (n = 3)	8	6.4	4.8	3.8	15.4

Abbreviations: CAT, contrast arrival time; SD, standard deviation; P25 _____, P75 _____

4 | DISCUSSION

The quantitative CEUS parameters of neoplastic and non-neoplastic lesions of the urinary bladder in canine patients were investigated. Among the analyzed parameters, only FT was found to be potentially useful for distinguishing neoplastic and non-neoplastic lesions of the urinary bladder. No other parameters were distinctive for neoplastic and non-neoplastic lesions of the urinary bladder. The second hypothesis related to the influence of CAT in the evaluation of TICs was not supported.

The ROC analyses demonstrated that FT was the most sensitive and specific parameter of the TIC in distinguishing neoplastic and non-neoplastic conditions, with 10.49 s as a cut-off to discriminate between the two groups. As shown in Table 1, the FT averages of neoplastic and non-neoplastic groups differed (10.6 s and 22.24 s, respectively).

In the box plot the distribution of both groups is wide, particularly in the non-neoplastic group (Fig. 4). Moreover, results are not normally distributed, with one outlier in the neoplastic group, which can be expected in a pilot study with a small sample size. Addition-

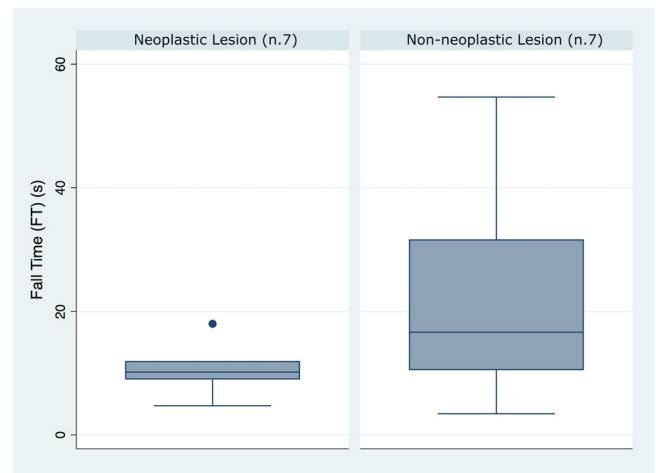

**FIGURE 4** Box plot showing the distribution of Fall Time values in patients belonging to the neoplastic (n = 7) and non-neoplastic (n = 7) group [Color figure can be viewed at wileyonlinelibrary.com]

ally, the ROI selection was challenging in cases without evidence of a well-defined protruding mass, potentially altering the results, such as in patients with non-polypoid cystitis (Fig. 2). A sensitivity and specificity of 75% has a limited usefulness in a clinical setting. However, median values of the two groups were different, suggesting that this value may potentially be of interest in a study with a larger population.

The CAT parameter was highly variable between individuals of different sizes. However, analysis of the ROC curves did not reveal a decrease in the sensitivity and specificity of any of the TIC parameters,

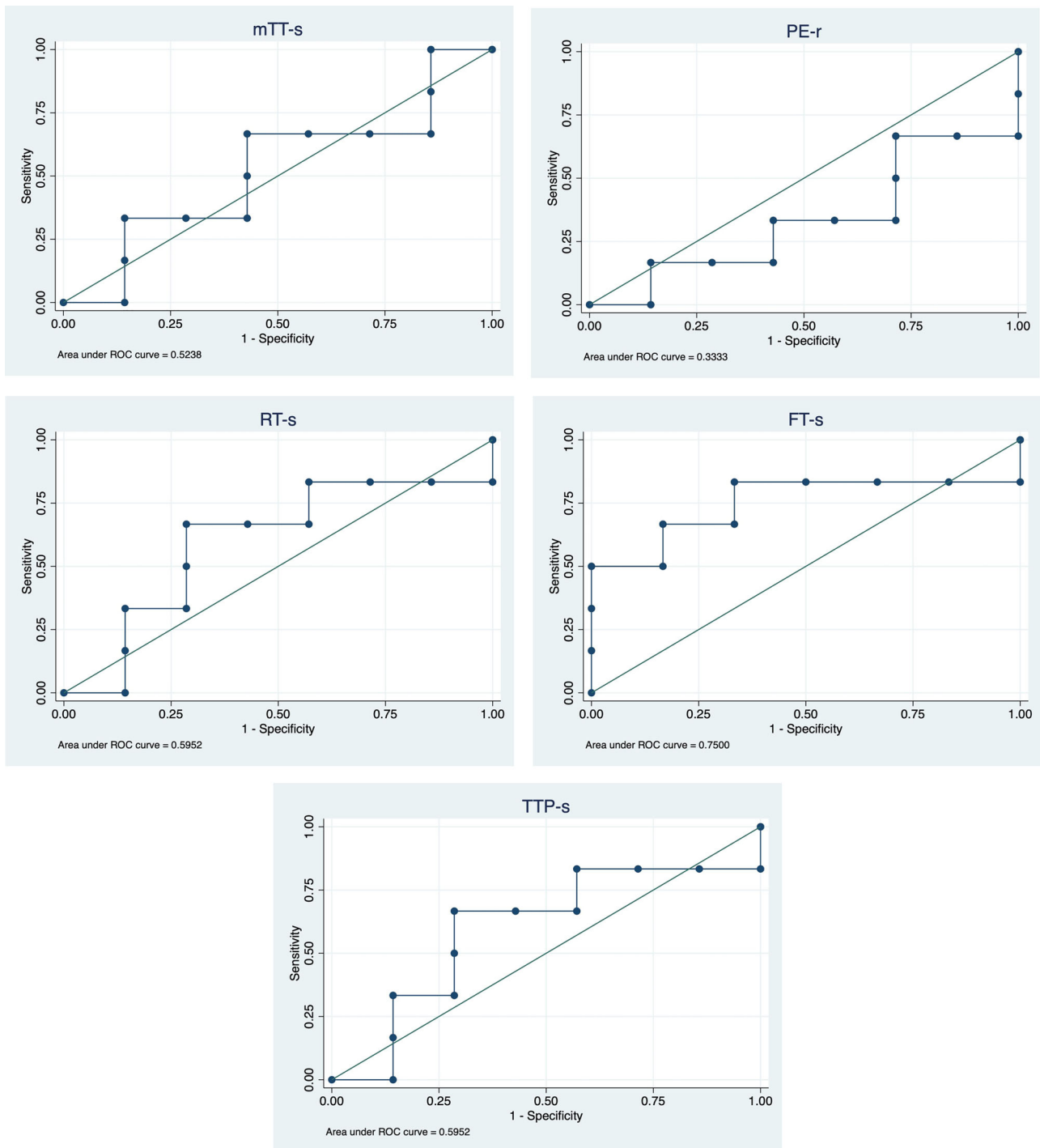

FIGURE 5 ROC curves of mTT-s, PE-r, RT-s, FT-s, TTP-s [Color figure can be viewed at wileyonlinelibrary.com]

including or removing the CAT value. This may be related to the over-representation of medium-sized dogs in our sample (9/14). The advantage of the software that does not take CAT into account when processing TICs may not have been detected in this study; however, it might be more evident in a population with a larger representation of toy/small and large/giant breeds, with a significantly longer or shorter CAT due to the related anatomical differences influencing contrast medium kinematics.

In veterinary medicine, few studies have evaluated the use of quantitative CEUS TICs for urinary bladder lesions. Pollard et al. reported that CEUS is a feasible technique for the evaluation of the lower urinary tract in dogs: in the cited study, a different contrast agent was used. However, no correlation between CEUS findings, vascular endothelial growth factor concentration, and criteria for assessing response to chemotherapy was found.³² Another recently published study, which aimed to describe the use of both qualitative and quantitative CEUS of

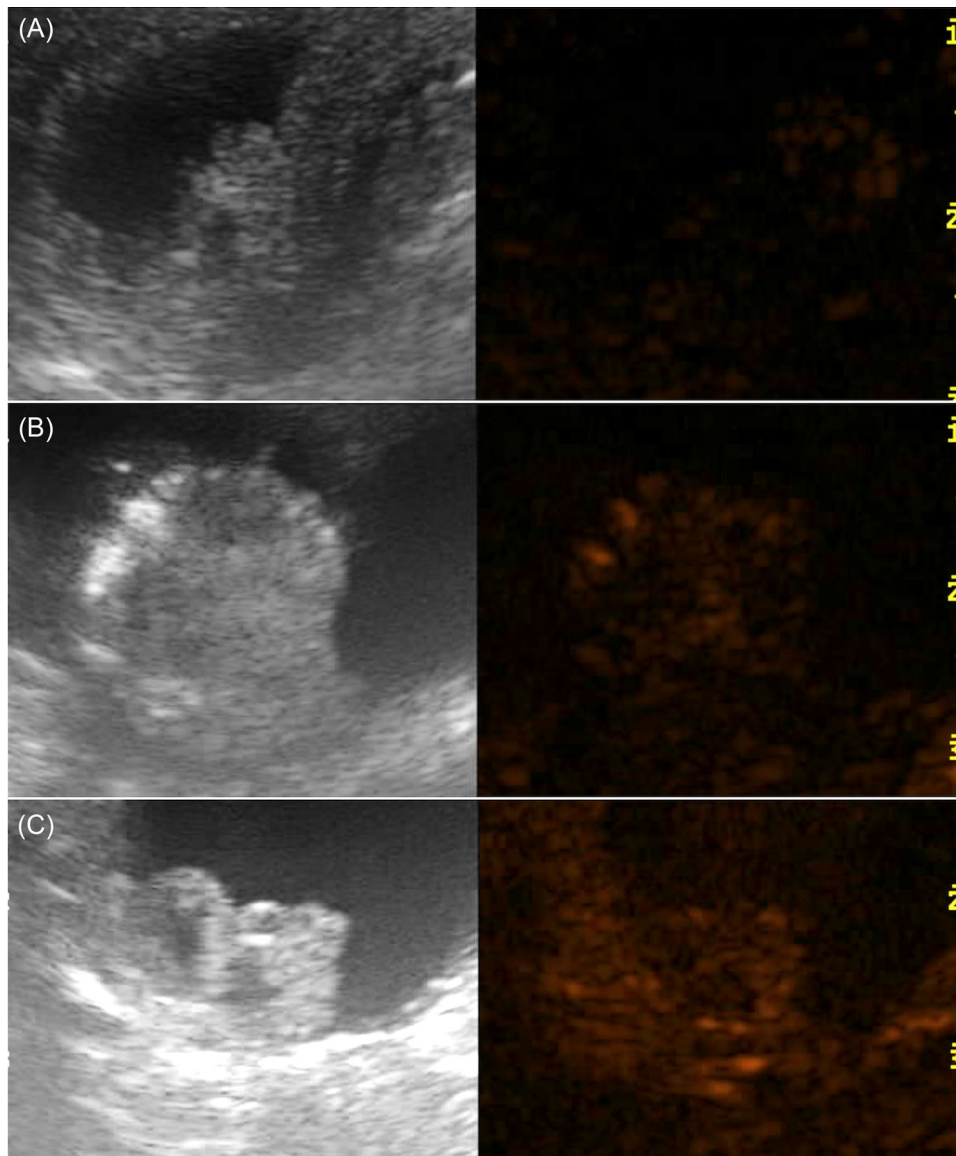

FIGURE 6 Contrast-enhanced US images obtained with a multi-frequency (10-19 MHz) micro convex electronic array probes with a mechanical index of 0.3 after the injection of Sonovue. Images display three different urinary bladder lesion at the peak of contrast enhancement showing mild homogeneous enhancement (A), moderate heterogeneous enhancement (B), marked heterogeneous enhancement (C). Final diagnosis revealed inflammatory cystitis (A), urothelial cell carcinoma (B, C) [Color figure can be viewed at [wileyonlinelibrary.com](https://onlinelibrary.wiley.com/terms-and-conditions)]

UCC, reported that qualitative perfusion pattern analysis is more reliable than quantitative parameters to reach a definitive diagnosis as the US enhancement measurement might be influenced by many variables, such as cardiac output, blood pressure, and respiratory rate.³⁰

In our study qualitative analysis of CEUS pattern showed a moderate to marked heterogeneous enhancement of the neoplastic lesion, in accordance with previous reports.³⁰ A heterogeneous CEUS pattern is therefore more indicative of neoplastic infiltration while contrast intensity is overlapping between neoplastic and inflammatory lesions. In this group of dogs, the TIC shape of neoplastic and non-neoplastic lesions was different. The development of easily accessible techniques that allow objective quantification of vascular patterns, such as quantitative CEUS, might be beneficial for the early dif-

ferentiation of neoplastic and inflammatory lesions of the urinary bladder.

The small sample size of this study limited our ability to evaluate predisposition of breed, sex, and age or to compare findings with the previous literature. However, in accordance with previous studies, UCC appeared to be the most common in our sample, as it represented all tumors included in the study.²⁹⁻³¹ Additionally, dogs with neoplastic diseases included predisposed breeds, such as West Highland White Terrier, Scottish Terrier, and Cocker Spaniel.^{17;22;34;35-36} Transurethral cystoscopy biopsy could be considered the preferred diagnostic method in females; however, in male dogs, this method has been reported to be accurate in only 65% of cases.³⁷ Urine cytology can lead to numerous false-positive and

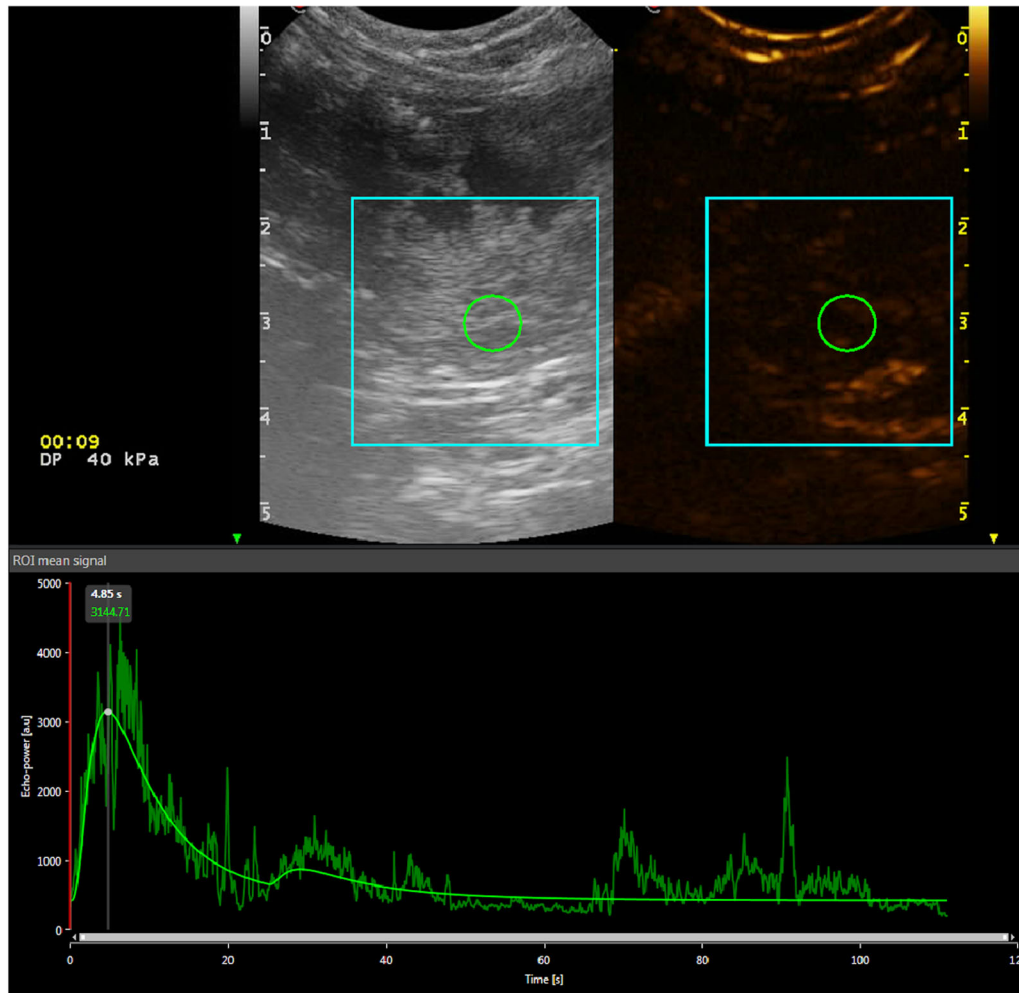

FIGURE 7 Placement of the region of interest (ROI) within the parenchyma of an urothelial cell carcinoma for quantitative analysis of the mass enhancement using Vue Box commercial software. The ROI is placed within the mass, maintaining distance from areas of necrosis and lesion margins to avoid including peripheral tissues within the ROI. A time intensity curve is generated from the ROI [Color figure can be viewed at wileyonlinelibrary.com]

false-negative results, while percutaneous biopsies have been shown to increase the risk of needle-track implantation; therefore, many authors recommend traumatic urethral catheterization to obtain a cytologic diagnosis of UCC.^{5:15;17;38}

The first limitation of this study is the small sample size, which did not allow us to reliably define cut-offs for each TIC parameter. Indeed, the power analysis with our sample was 14%, which is limited for a comparison between groups. The choice of selecting ROIs based on bladder lesions appearance meant that different depths were used, and this may have affected the SI, altering the results. Additionally, in cases of thin urinary bladder mural lesions the ROI selection proved to be particularly challenging. Furthermore, the sample was not heterogeneous in terms of patient size; therefore, it was not possible to adequately investigate the influence of CAT on the accuracy of the curves. Another limitation is the failure to consider heart rate and blood pressure, which could have provided interesting information about TIC variability. Additionally, the group of malignant neoplasia included only UCC; therefore, TICs might vary with other types of tumors.

In conclusion, the results of this pilot study suggest that neoplastic and non-neoplastic diseases may present different TICs. A FT higher than 10.49 s may be the only reliable cut-off to help characterizing neoplastic and non-neoplastic lesions of the urinary bladder in dogs, although this result must be interpreted with caution. A combination of laboratory findings, standard B-mode ultrasound and qualitative and quantitative CEUS analysis is still needed for further evaluation along with cytopathological confirmation. However, the results of this study need to be tested and statistically analyzed on a larger sample since the proposed cut-off provides only limited information on the nature of UB lesions on CEUS.

5 | LIST OF AUTHOR CONTRIBUTION

Category 1

- a) Conception and Design: Spediacci, Liuti, Longo
- b) Acquisition of Data: Israeliantz, Liuti, Longo

c) Analysis and Interpretation of Data: Spediacci, Manfredi, Sala, Longo, Zani, Di Giancamillo

Category 2

a) Drafting the Article: Spediacci, Manfredi, Sala

b) Revising Article for Intellectual Content: Spediacci, Manfredi, Liuti, Israeliantz, Longo, Sala, Zani, Di Giancamillo

Category 3

a) Final Approval of the Completed Article: Spediacci, Manfredi, Liuti, Israeliantz, Longo, Sala, Zani, Di Giancamillo

Category 4

a) Agreement to be accountable for all aspects of the work in ensuring that questions related to the accuracy or integrity of any part of the work are appropriately investigated and resolved: Spediacci, Manfredi, Liuti, Israeliantz, Longo, Sala, Zani, Di Giancamillo

CONFLICT OF INTEREST

the authors declare that there are no financial interests related to article content.

ACKNOWLEDGMENTS

The authors would like to thank the owners of the patients selected for this study, the Oncology and Pathology Departments from the Easter Bush Veterinary Centre and Dr. Helen Brown from the Roslin Institute for their collaboration and involvement in the study. This study was not supported by a grant

Open Access Funding provided by Universita degli Studi di Milano within the CRUI-CARE Agreement.

ORCID

Carlotta Spediacci  <https://orcid.org/0000-0002-2336-307X>

Martina Manfredi  <https://orcid.org/0000-0002-1721-3884>

Tiziana Liuti  <https://orcid.org/0000-0002-9736-9159>

Nicolas Israeliantz  <https://orcid.org/0000-0002-8472-094X>

Davide Danilo Zani  <https://orcid.org/0000-0002-0444-2784>

Maurizio Longo  <https://orcid.org/0000-0002-6838-8430>

REFERENCES

- Osborne CA, Low DG, Perman V, et al. Neoplasms of the canine and feline urinary bladder: incidence, etiologic factors, occurrence and pathologic features. *Am J Vet Res* 1968; 29: 2041–2055.
- Nicolau C, Bunesch L, Sebastia C, et al. Diagnosis of bladder cancer: contrast-enhanced ultrasound. *Abdom Imaging* 2010; 35: 494–503.
- Esplin DG. Urinary bladder fibromas in dogs: 51 cases (1981–1985). *J Am Vet Med Assoc* 1987; 190: 440–444.
- Liptak JM, Dernel WS, Withrow SJ. Haemangiosarcoma of the urinary bladder in a dog. *Aust Vet J* 2004; 82: 215–217.
- Mutsaers AJ, Widmer WR, Knapp DW. Canine transitional cell carcinoma. *J Vet Intern Med* 2003; 17: 136–144.
- Kundu P, Ghosh D. Ultrasonographic study of urinary bladder diseases in dogs. *Indian J Vet Surg* 2006; 27: 33–34.
- Petite A, Busoni V, Heinen MP, Billen F, Snaps F. Radiographic and ultrasonographic findings of emphysematous cystitis in four nondiabetic female dogs. *Vet Radiol Ultrasound* 2006; 47: 90–93.
- Robotti G, Lanfranchi D. Urinary tract diseases in dogs: US findings. A mini pictorial essays. *J Ultrasound* 2013; 16: 93–96.
- Biller DS, Partington BP, Miyabayashi T. Sonographic investigation of transitional cell carcinoma of the urinary bladder in small animals. Le Veile R. *Vet Radiol Ultrasound* 1992; 33: 103–107.
- Dinesh D, Behl SM, Singh P, Tayal R, Pal M, Chandolia RK. Diagnosis of urinary bladder diseases in dogs by using two-dimensional and three-dimensional ultrasonography. *Vet World* 2015; EISSN: 2231-0916; 8: 819–822.
- Hamlin AN, Chadwick LE, Fox-Alvarez SA, Hostnik ET. Ultrasound characteristics of feline urinary bladder transitional cell carcinoma are similar to canine urinary bladder transitional cell carcinoma. *Vet Radiol Ultrasound* 2019; 60: 552–559.
- Hanazono K, Fukumoto S, Endo Y, Ueno H, Kadosawa T, Uchida T. Ultrasonographic findings related to prognosis in canine transitional cell carcinoma. *Vet Radiol Ultrasound* 2014; 55: 79–84.
- Jennifear H, Amy S, Tidwell D. Ultrasonographic appearance of urethral transitional cell carcinoma in ten dogs. *Veterinary Radiology & Ultrasound*; 1996: 293–292 99.
- Wilson HM, Chun R, Larson SV, Kurzman ID, Vail DM. Clinical signs, treatments, and outcome in cats with transitional cell carcinoma of urinary bladder: 20 cases (1990–2004). *J Am Vet Med Assoc* 2007; 231: 101–106.
- Nyland TG, Wallack ST, Wisner ER. Needle-tract implantation following US-guided fine-needle aspiration biopsy of transitional cell carcinoma of the bladder, urethra, and prostate. *Vet Radiol Ultrasound* 2002; 43: 50–53.
- Takiguchi M, Inaba M. Diagnostic ultrasound of polypoid cystitis in dogs. *J Vet Med Sci* 2005; 67: 57–61.
- Fulkerson CM, Knapp DW. Management of transitional cell carcinoma of the urinary bladder in dogs: a review. *Vet J* 2015; 205: 217–225.
- Anderson WI, Dunham BM, King JM, Scott DW. Presumptive subcutaneous surgical transplantation of a urinary bladder transitional cell carcinoma in a dog. *Cornell Vet* 1989; 79: 263–266.
- Drudi FM, Cantisani V, Liberatore M, Iori F, Erturk SM, Cristini C, Di Pierro G, D'Ambrosio U, Malpassini F, De Felice C, Di Leo N. Role of low-mechanical index CEUS in the differentiation between low and high grade bladder carcinoma: a pilot study. *Ultraschall Med* 2010; 31: 589–595.
- Francisca G, Adamo Bellini S, Scarano F, et al. Correlation of transabdominal sonographic and cystoscopic findings in the diagnosis of focal abnormalities of the urinary bladder wall. A prospective study. *JUM* 2008; 27: 887–894.
- Li QY, Tang J, He EH, Li YM, Zhou Y, Zhang X, Chen G. Clinical utility of three-dimensional contrast-enhanced ultrasound in the differentiation between noninvasive and invasive neoplasms of urinary bladder. *Eur J Radiol* 2012; 81: 2936–2942.
- Nicolau C, Bunesch L, Peri L, Salvador R, Corral JM, Mallofre C, Sebastia C. Accuracy of contrast-enhanced ultrasound in the detection of bladder cancer. *Br J Radiol* 2011; 84: 1091–1099.
- Piscaglia F, Nolsee C, Dietrich F, Cosgrove D, Gija OH, Bachmann M, Albrecht T, Barozzi L, Berlotto M, et al. The EFSUMB guid-lines and recommendations on the clinical practice of contrast enhanced ultrasound (CEUS): update 2011 on non-hepatic applications. *Ultraschall Med* 2012; 33: 33–59.
- Klibanov AL, Rasche PT, Hughes MS, et al. Detection of individual microbubbles of an ultrasound contrast agent: fundamental and pulse inversion imaging. *Acad Radiol* 2002; 9(suppl 2):S279–S281.
- Quaia E. Classification and safety of microbubble-based contrast agents. In: Quaia E, (Ed.), *Contrast Media in Ultrasonography. Basic Principles and Clinical Applications* 2005; Springer: Germany; pp. 3–14.
- Seiler GS, Brown JC, Reetz JA, Taeymans O, Bucknoff M, Rossi F, Ohlerth S, et al. Safety of contrast-enhanced ultrasonography in dogs and cats: 488 cases (2002–2011). *J Am Vet Med Assoc* 2013; 242: 1255–1259.
- Fus ŁP, Górnicka B. Role of angiogenesis in urothelial bladder carcinoma. *Cent European J Urol*. 2016; 69(3):258–263.

28. Tang MX, Mulvana H, Gauthier T, et al. Quantitative contrast-enhanced ultrasound imaging: a review of sources of variability. *Interface Focus*. 2011;1(4):520-539.
29. Caruso G, Salvaggio G, Campisi A, et al. Bladder tumor staging: comparison of contrast-enhanced and Gray-Scale Ultrasound. *American Journal of Roentgenology* 2010;194:151-156.
30. Macri F, Di Pietro S, Mangano C, Pugliese M, Mazzullo G, Iannelli NM, Angileri V, Morabito S, De Majo M. Quantitative evaluation of canine urinary bladder transitional cell carcinoma using contrast-enhanced ultrasonography. *BMC Vet Res* 2018;14:84.
31. Norris AM, Laing EJ, Valli VEO, et al. Canine bladder and urethral tumors: a retrospective study of 115 cases (1980-1985). *J Vet Intern Med* 1992;6:145-153.
32. Pollard RE, Watson KD, Hu X, Ingham E, Ferrara KW. Feasibility of quantitative contrast ultrasound imaging of bladder tumors in dogs. *Can Vet J* 2017;58:70-72.
33. Hanley JA, McNeil BJ. The meaning and use of the area under a receiver operating characteristic (ROC) curve. *Radiology*. 1982 Apr;143(1):29-36.
34. Knapp DW. 1995. Medical therapy of canine transitional cell carcinoma of the urinary bladder. In: Bonagura, J.D., ed. *Kirk's Current Veterinary Therapy XII*; WB Saunders: Philadelphia, PA; pp. 1016-1018.
35. Bryan JN, Keeler MR, Henry CJ, Bryan ME, Hahn AW, Caldwell CW. A population study of neutering status as a risk factor for canine prostate cancer. *Prostate* 2007;67:1174-1181.
36. Raghavan M, Knapp DW, Dawson MH, Bonney PL, Glickman LT. Topical flea and tick pesticides and the risk of transitional cell carcinoma of the urinary bladder in Scottish Terriers. *J Am Vet Med Assoc* 2004;225: 389-394.
37. Childress MO, Adams LG, Ramos-Vara JA, Freeman LJ, He S, Constable PD, Knapp DW. Results of biopsy via transurethral cystoscopy and cystotomy for diagnosis of transitional cell carcinoma of the urinary bladder and urethra in dogs: 92 cases (2003-2008). *J Am Vet Med Assoc* 2011; 239:350-356.
38. Knapp D, McMillan S. 2013. Tumors of the urinary system. In: Withrow, S.J., Page, R.L., Eds. *Withrow & MacEwen's Small Animal Clinical Oncology*, 5th ed.; Elsevier: St. Louis, MO, USA; pp. 572-582.
39. Inoue K, Kamada M, Slaton JW, Fukata S, Yoshikawa C, Tamboli P, Dinney CP, Shuin T. The prognostic value of angiogenesis and metastasis-related genes for progression of transitional cell carcinoma of the renal pelvis and ureter. *Clin Cancer Res*. 2002 Jun;8(6): 1863-70.
40. Mohammed SI, Bennett PF, Craig BA, Glickman NW, Mutsaers AJ, Snyder PW, Widmer WR, DeGortari AE, Bonney PL, Knapp DW. Effects of the cyclooxygenase inhibitor, piroxicam, on tumor response, apoptosis, and angiogenesis in a canine model of human invasive urinary bladder cancer. *Cancer Res*. 2002 Jan 15;62(2):356-8.

How to cite this article: Spediacci C, Manfredi M, Sala G, et al. Full time may be a reliable discriminator between neoplastic and non-neoplastic urinary bladder lesions in dogs undergoing contrast-enhanced ultrasound: a pilot study. *Vet Radiol Ultrasound*. 2022;63:609-619.
<https://doi.org/10.1111/vru.13105>