

HCV-related rheumatic manifestations and therapeutic strategies

Marco Sebastiani¹, Dilia Giuggioli¹, Michele Colaci¹, Poupak Fallahi², Laura Gragnani³, Alessandro Antonelli², Anna Linda Zignego³, and Clodoveo Ferri¹

¹*Chair and Rheumatology Unit, University of Modena and Reggio Emilia, Medical School, Azienda Ospedaliero-Universitaria, Policlinico di Modena, Modena, Italy.*

²*Department of Internal Medicine, School of Medicine, University of Pisa, Pisa, Italy*

³*Center for Systemic Manifestations of Hepatitis Viruses (MASVE), Department of Experimental and Clinical Medicine, University of Florence, Florence, Italy*

Running title: *HCV-related rheumatic diseases and therapy*

Key words: hepatitis C virus, HCV, mixed cryoglobulinemia, vasculitis, arthritis, Sjögren's syndrome, osteosclerosis, lymphoma, antiviral, rituximab

Words count of the abstract: 177

Words count of the text: 2,953

Corresponding author:

Prof. Clodoveo Ferri, MD
Rheumatology Unit, Dpt of Internal Medicine
University of Modena and Reggio E., Policlinico di Modena
Via del Pozzo, 71, 41100 Modena, Italy
Tel +39-059-4222279; Fax +39-059-4223007; E-mail: clferri@unimore.it

Abstract

A great number of hepatic and extrahepatic immune-system disorders may complicate a percentage of patients with hepatitis C virus (HCV) infection that is both hepatotropic and lymphotropic agent; the resulting clinical phenotypes can be grouped into the so-called HCV syndrome. This latter includes various rheumatic disorders that are characterized by frequent clinico-serological overlap; therefore, correct patients' classification is necessary before therapeutic decisions are made. The management of these conditions is particularly difficult because of the coexistence of viral infection and complex immunological alterations. In this context, cryoglobulinemic vasculitis represents the prototype of HCV-related rheumatic disorders that can be treated at different levels by means of etiological (antivirals) and/or pathogenetic/symptomatic treatments (rituximab, cyclophosphamide, steroids, plasmapheresis, etc). In clinical practice, the therapeutic strategy should be modulated according to the specific symptoms combination and the severity/activity, and always tailored to each individual patient's conditions.

This review focuses on the clinico-diagnostic assessments and therapeutical approaches of some rheumatic disorders complicating HCV infection, mainly arthritis, sicca syndrome, and osteosclerosis; while, cryoglobulinemic vasculitis is comprehensively examined in another article of the present issue.

Introduction

Hepatitis C virus (HCV) is a member of the *Flaviviridae* family, splitted into 7 major genotypes, globally distributed, even though with wide geographic variations. Discovered in the early 1990s, it was recognized as the cause of the former non-A/non-B chronic hepatitis (1); moreover, several epidemiological, clinico-pathological, and laboratory studies definitely ascertained the etiologic role of this virus in mixed cryoglobulinemia syndrome (MCs) or cryoglobulinemic vasculitis (CV) (2, 3); these synonyms are referred to systemic autoimmune disease, typically featured by serum mixed cryoglobulins, orthostatic purpura, and variable visceral organ involvement (4-7). In particular, the demonstration of HCV lymphotropism represented a crucial point in the knowledge of the pathogenesis of CV and other autoimmune disorders potentially associated to HCV (8, 9). The majority of individuals with HCV infection are asymptomatic, often for long-time period or for their entire life, and only a limited but relevant number of subjects may develop hepatic as well as extrahepatic diseases; these latter frequently represent a late complication of long-lasting viral infection (4, 10).

We previously proposed the term 'HCV syndrome' referring to the constellation of virus-driven clinical conditions (11), including both hepatic, organ-specific, systemic autoimmune disorders, and also malignancies (4, 6, 7, 10, 11). The different clinical phenotypes of HCV-syndrome can be the results of genetic/environmental co-factors as suggested by the heterogeneous geographical prevalence of single HCV-associated manifestations, and it is now clear that some genetic variants in HCV infected people can predispose to the development of CV, in particular with regard to the MHC class II and NOTCH4 genes (4, 6, 7, 10-15).

A number of rheumatic disorders can be correlated to HCV infection, even if with largely variable frequency. The prototype of such etiopathogenetic linking is the HCV-related MCs, while for some other conditions the association is just anecdotally observed (4, 10, 11, 16-20; Fig. 1). It is relatively frequent to observe a clinical overlap between CV and other rheumatological disorders, mainly Sjögren's syndrome (SS) or rheumatoid arthritis (RA) (4, 10, 11, 16, 17, 11-23; Fig. 2). In other cases, the latter rheumatic diseases are independently associated to the chronic HCV infection.

Therapeutic strategies of HCV-related rheumatic diseases.

Therapeutic approach to different HCV-related disorders, including rheumatic diseases, should be chosen on the basis of the etiopathogenetic cascade responsible for HCV syndrome (Fig. 3, left). This is a multifactorial and multistep process possibly promoted by different co-factors; namely, HCV infection, predisposing genetic factors and, possibly, unknown environmental/toxic triggers (6, 8, 24). The HCV lymphotropism may trigger complex immune-system alterations with prominent 'benign' lymphoproliferation, from one side, as well as important oncogenetic abnormalities, from another side. These pathological chances may be the result of different pathogenetic mechanisms not mutually exclusive: viral antigens (core, envelope E2, NS3, NS4, NS5A proteins) may exert a chronic stimulus on the host immune system, the high-affinity binding between HCV-E2 and CD81 and consequent t(14;18) translocation with bcl-2 proto-oncogene activation, a cross-reaction between particular HCV antigens and host autoantigens, i.e. a molecular mimicry mechanism, and a direct infection of B-lymphocytes by HCV directly responsible for neoplastic cell transformation (25-27). Predisposing host

factors may include particular HLA alleles, and both metabolic and hormonal conditions (28-37). The main consequence is a 'benign' B-cell proliferation with production of various autoantibodies, among which rheumatoid factor (RF) and cryo- and non-cryoprecipitable immune complexes (IC). These serological alterations may be correlated with different organ- and non-organ-specific autoimmune disorders, including the systemic manifestations of CV. Moreover, the activation of Bcl2 proto-oncogene, responsible for prolonged B cell survival, and the miR-26b downregulation may be predisposing conditions to a frank B-cell non-Hodgkin's lymphomas (B-NHL) and other malignancies, mainly hepatocellular carcinoma (HCC) and papillary thyroid cancer (4, 6, 8, 9, 11, 29, 38-50). The appearance of malignant neoplasias can be seen in a small but significant percentage of patients, usually as a late complication (45-47). Both immunological and neoplastic disorders show a clinico-serological and pathological overlap. Often, autoimmune organ-specific manifestations may evolve to systemic conditions, such as CV, and less frequently to overt malignancies. Conversely, it is not uncommon that patients with malignancies develop one or more autoimmune manifestations. In this scenario, CV is at the crossing road between autoimmune and neoplastic disorders (4, 6, 11, 24, 51).

There are not comprehensive therapeutical guidelines for the HCV syndrome because of the complexity of its pathogenetic and clinico-prognostic characteristics; we can adopt in part the therapeutical strategy used for MCs, which often encompasses the different clinical variants of HCV syndrome. This therapeutical approach is essentially based on three main levels of intervention: 1. the etiological treatment, by means of antiviral drugs directed at HCV eradication; 2. the pathogenetic therapies, with immunomodulating and/or antineoplastic drugs; 3. the pathogenetic/symptomatic therapies, such as corticosteroids and plasma exchange (4, 12, 52; Fig. 3, right).

The following paragraphs focus on some rheumatic diseases potentially correlated to HCV infection, namely arthritis, sicca syndrome, and osteosclerosis, while the treatment of classical CV is considered in detail in another article of the present issue.

Arthritis

The presence of arthritis has been described in about 2-3 percent of individuals with chronic HCV infection; in fact, while arthralgias can be included among the most frequent symptoms (60-70%) of HCV-positive patients, clear signs of sinovitis are less commonly observed (4, 10, 16, 22).

Furthermore, a few cohort studies have suggested an etiologic role of HCV in RA patients; however, to date, clear evidence of a pathogenetic role of HCV in patients with classical RA is lacking (41-47, 51-57).

Furthermore, a specific entity called HCV-related arthritis has been hypothesized; it is classified as a 'reactive' arthritis, even though in some individuals HCV-related chronic polyarthritis may mimic classical RA. In these instances, a clear distinction of this clinical variant from classical RA is often difficult (Fig. 2). Moreover, arthritis due to HCV is frequently described as "rheumatoid-like", mainly in the presence of chronic symmetrical polyarthritis; more than 50% of these patients may satisfy the criteria for RA classification; namely, arthritis of three or more joint areas, arthritis of hand joints, symmetric arthritis, alteration of acute-phase reactants, and RF seropositivity (58).

Usually, HCV-related polyarthritis shows a benign, often fluctuating clinical course (4, 10, 11, 52). The majority of patients develop polyarticular disease, being the small joints (metacarpophalangeal, proximal interphalangeal, wrists and ankles) primarily involved; in some patients synovitis may also affect shoulders and knees, and large

joint effusions have been described in 10-30% of cases as mono-/oligoarthritis (4, 10, 16, 22, 57). The presence of serum rheumatoid factor is quite common, in the absence of rheumatoid nodules, periarticular osteopenia or articular destruction, even if erosive findings can be observed in 1/3 of cases (4, 10, 16, 22, 57). The erythrocyte sedimentation rate is within normal limits in about half patients; more interestingly, serum anti-cyclic citrullinated peptide (anti-CCP) antibodies are invariably absent in HCV-related oligo-/polyarthritis with/without cryoglobulinemia (4, 10, 16, 22; Fig. 4).

A peculiar subset of HCV patients with arthritis is represented by CV-associated arthritis. The latter usually is oligo-monoarticular, affecting the large joints of lower limbs, where the purpuric lesions are particularly frequent; furthermore, it is generally asymmetrical, intermittent, non-erosive, and characterized by better prognosis (4, 10, 16, 22, 57).

Finally, given the relatively high prevalence of both HCV infection and RA in the general population it is not rare to observe a mere association between the virus and RA. Therefore, a virological and clinico-serological evaluation is mandatory in all cases of patients referred for arthritis in order to detect the presence of HCV infection; in this instance, the differential diagnosis between the simple comorbidity, i.e. classical RA plus HCV infection, and HCV-related arthritis is necessary (59-63; Fig. 4).

In patients with concomitant HCV infection and arthritis (Fig. 3-4) the treatment may include both antivirals (12, 49, 50, 52, 60, 61) and immune-modulating treatments, i.e. steroids, hydroxychloroquine, other disease-modifying anti-rheumatic drugs (DMARDs); when necessary, the use of biological DMARDs such as tumour-necrosis-factor-alpha-blocking agents (anti-TNF-alpha) or rituximab, seem to be useful and safe (16, 53, 55, 65-67).

On the contrary, the gold standard treatment of HCV-related arthritis has not yet been established and can be particularly difficult in the majority of treated patients. Generally, treatment with hydroxychloroquine (HCQ) and low doses of steroids is safe and effective in controlling arthritic manifestations, even in association to antiviral treatment. However, careful monitoring of interferon-alpha (IFN α) and ribavirin treatment is mandatory, owing to the potential 'arthritogenic' effect due to the immunoregulatory properties of IFN α ; indeed the use of IFN α may be associated with adverse effects, including the worsening of arthropathy, despite its usefulness in the treatment of type C hepatitis (2, 16, 52-54, 67-74).

The recent introduction of interferon-free anti-HCV therapies seems to be very promising; it may lead to viral eradication without the above-mentioned side-effects (75-77, Zignego et al. in this issue).

In summary, we can classify patients with HCV infection and arthritis as a) simple comorbidity -HCV infection and definite RA- and b) HCV-related arthritis in the setting of apparently isolated HCV infection with more or less recognizable liver involvement or in the context of MCs (53; Fig. 4). The first condition may be treated with the strategies commonly used for RA with some precautions in consideration of the concomitant viral infection and possible liver involvement. Besides HCQ, other traditional DMARDs, i.e. methotrexate or leflunomide, may be used after careful liver involvement evaluation; while biologics such as anti-TNF-alpha and rituximab can be usefully employed without significant side-effects in HCV-positive RA patients (16, 53, 55, 63, 65-67). Indeed, careful hepatologic evaluation of these patients is always mandatory, taking into account the opportunity of antiviral treatments (52, 64, 67, 70, 71). On the whole, patients with concomitant RA and HCV infection deserve the same clinical assessment and monitoring of HCV-related arthritis with/without CV; yet, they may present an increased risk to develop some

HCV-associated complications including B-cell NHL, even as consequence of immunomodulating therapies (16, 52, 53, 55, 63, 65-67).

Sicca syndrome

While the possible involvement of HCV in the pathogenesis of Sjögren's syndrome (SS) is still a controversial topic (17, 78-80; Fig. 2), differential diagnosis between CV and primary SS may be very difficult in individual cases, such as patients with sicca syndrome, serum mixed cryoglobulins, HCV infection, and anti-RoSSA/LaSSB antibodies; these latter generally at low serum concentration (17, 78-80). This peculiar symptom complex that may satisfy classification criteria of both CV and primary SS seems to identify a worse clinical variant, more frequently complicated by malignant lymphoma (17, 78-80). It is preferable to consider patients with this peculiar condition as having overlapping SS/CV syndrome that should be treated according to individual, prominent clinical manifestations (17, 53, 78-80).

The presence in the clinical practice of overlapping SS/CV syndrome suggests that HCV may trigger complex immunological alterations that, in genetically predisposed subjects, may cause various clinical phenotypes mimicking distinct or a combination of well-known disorders, such as RA, SS, dermatomyositis, etc. (16, 17, 53) (Fig. 3).

Antiviral treatment with IFN α and ribavirin seems to improve the sicca syndrome in HCV-positive patients, even if serious immune-mediated adverse events have been observed (16, 52-54, 67-74). Besides topical treatments and hygienic precautions that may partially improve the patient's quality of life, there is not specific systemic treatment of HCV-infected patients with apparently isolated sicca syndrome. It can be managed in the context of underlying disorder, from type C hepatitis to overt MCs. As for CV or SS, the possible complication with malignant lymphomas must be taken into account also in these patients (17, 80).

Osteosclerosis

Osteosclerosis is a very uncommon condition described in adults infected with HCV (16, 53, 81-85); since 1992, about 20 cases of HCAO have been reported in patients who acquired hepatitis C from blood transfusions and even possibly acupuncture, rather than intravenous drug abusers; it can be defined as an acquired, painful skeletal disorder characterized by a marked increase of bone mass (16, 53, 81-87). Clinically, osteosclerosis is characterized by nonspecific, often diffuse bony pain and tenderness over involved bones due to periosteal stretching, in the absence of joint swelling or motion limitation. Radiograph examination shows bony sclerosis and thickening of the long-bone cortices, mainly diaphyseal cortices. Laboratory investigations frequently reveal abnormally increased markers of bone formation (alkalinephosphatase (ALP) and bone-specific ALP, osteocalcin); these serological alterations were mirrored by the marked increase of bone mass (BMD) and enhanced radionuclide uptake at scintigraphy (^{99m}Tc -MDP). Bone biopsy shows increased number and thickness of trabeculae with parallel reduction of bone marrow (16, 81-87). Compared to the large diffusion of HCV, only a very small percentage of infected patients may develop osteosclerosis. The pathogenesis of this rare syndrome is still unknown. It has been suggested that HCV alone or in combination of other unknown agent(s) may infect and alter bone cells or their precursors in predisposed subjects. These specific alterations might be mediated by the production of bone growth factors, such as insulin-like growth factors or osteoprotegerin (81-86). The pathogenetic role of this latter factor seems to be relevant; an imbalance in the osteoprotegerin/RANKL system leading to a

predominance of osteoprotegerin has been documented (81-87). Less than 20 cases of HCV-associated osteosclerosis were described to date (16, 53, 83-87); besides the possible relevance in the clinical practice, this disorder presents some stimulating suggestions as regards virus-driven autoimmunity and bone tissue alterations.

The treatment with anti-resorptive agents in at least seven patients was ineffective (16, 53, 81-87); while symptomatic treatments may provide some benefit (16, 53, 81-87). In individual cases a partial or complete spontaneous remission of symptoms and/or bone sclerosis was observed during the follow-up (53, 81-87). Of interest, in a recently published case report (83) the antiviral therapy was followed by a recovery of skeletal sclerosis. The beneficial role of HCV eradication is particularly intriguing and should be confirmed in larger number of patients.

Miscellanea

The number of HCV-associated rheumatic diseases, as well as of other extrahepatic disorders, has progressively grown during the last two decades. Besides CV and the pathologic conditions described above, other rheumatic diseases have been associated to HCV infection; namely, myalgias, fibromyalgia, poly/dermatomyositis, polyarteritis nodosa, Behçet's syndrome, systemic lupus erythematosus, and anti-phospholipid syndrome (4, 16, 21, 88; Fig. 1).

The appearance of these disorders may be mainly correlated to specific host susceptibility to autoimmune disorders, as well as to viral factors such as different HCV genotypes, and/or variable contribution of unknown environmental co-factors (4, 6, 7, 10, 11, 16, 21, 88).

Myalgia has been referred by a significant number of patients (15%) from a large series of HCV-infected individuals (16, 21, 88). The pathogenesis of this symptom remains difficult to explain; the detection of viral genomic sequences within muscle fibers suggested a direct involvement of HCV in the pathogenesis of diffuse muscle pain (89). Fibromyalgia have also reported by some Authors in a significant percentage of patients with chronic HCV infection (90); but other studies carried out in patients with typical clinical manifestations of fibromyalgia did not confirm a significant association (91). On the other hand, the differential diagnosis between fibromyalgia and muscle pain, frequently associated to weakness and arthralgias, may be very difficult in the setting of HCV-positive patients, mainly in those with overt MCs (16, 21, 88). As for sicca syndrome and primary SS, some Authors suggest to consider the HCV-associated myalgias and the classical fibromyalgia as distinct entities (90).

Several case reports are present in the literature regarding the association of poly-dermatomyositis with HCV infection (21, 88, 92). Generally, these disorders appear in patients with long-lasting viral infection or may complicate IFN treatment (16, 21, 88). Similarly, cases of vasculitis involving medium-sized arteries suggesting the diagnosis of polyarteritis nodosa have been associated to HCV infection (93); in addition, HCV seropositivity has been reported in a significant percentage of patients with polyarteritis nodosa (94). This possible association is not surprising in consideration of the well-known relationship between polyarteritis nodosa and another hepatotropic virus, the HBV, responsible for a relevant number of patients with this vasculitis (95). Polyarteritis nodosa may share numerous clinical symptoms with CV; thus, patients with suspected HCV-associated polyarteritis nodosa should be correctly classified by means of wide clinico-serological and pathological work-up. As regards other possible HCV-associated disorders, namely Behçet's syndrome, systemic lupus erythematosus, and anti-phospholipid syndrome, data reported in the literature are generally anecdotal (16, 21, 88). Even if a possible causative role of HCV in these autoimmune diseases cannot be totally

excluded, these patients might be better classified as having a simple comorbidity. However, they invariably represent a troublesome clinical condition mainly with regards the therapeutical approach.

Conclusions

Considering the complexity of HCV syndrome, due to its variable composition of clinical symptoms with specific pathogenetic, clinical, and prognostic characteristics, it is impossible to draw comprehensive therapeutical guidelines. In clinical practice, it can be useful to look at the therapeutical strategy developed for patients with MCs, which encompasses the clinical variants of HCV syndrome, from organ-specific disorders to systemic autoimmune/neoplastic complications (Fig. 3; 4, 10-12, 17, 20, 83, 92-97). This therapeutic strategy is essentially based on three main levels of intervention (Fig. 3): etiological, pathogenetic, and/or symptomatic therapies; these three different therapeutic lines are not mutually exclusive (4, 12, 46). The preemptive use of the novel interferon-free antiviral drugs in HCV-infected individuals even in the absence of relevant clinical manifestations is a very critical issue, considering the necessary cost-benefit analysis (45, 46, 60, 73, Zignego et al. in this issue).

On the other hand, clinico-biological parameters predictive of possible recovery of immune-system alterations after HCV eradication are still lacking. Combined pathogenetic and symptomatic therapies may be able to improve the presence of one or more severe/active clinical symptoms of HCV syndrome, including rheumatic manifestations; the clinical usefulness of these treatments has been largely reported in cryoglobulinemic patients, particularly for patients treated with anti-CD20 monoclonal antibody therapy (45, 46, 60-63; see Giuggioli et al. in this issue).

The etiological, pathogenetic, and symptomatic treatments, in sequence or in combination, should be tailored on the single patient after a careful clinical evaluation (4, 12, 45, 46, 60-63). Given the possible complication of HCV infection with severe, life-threatening manifestation; a long-term clinical monitoring of HCV-infected patients, including those with mild or asymptomatic clinical variants, is mandatory.

References

1. Choo GL, Kuo G, Weiner AJ, et al. Isolation of a cDNA clone derived from a blood-borne non-A non-B viral hepatitis genome. *Science* 1989; 244: 359–61.
2. Ferri C, Marzo E, Longombardo G, Lombardini F, Greco F, Bombardieri S. Alpha-interferon in the treatment of mixed cryoglobulinemia patients. *International Cancer Update. Focus on Interferon Alfa 2b. Cannes, France. November 1-4, 1990. Eur J Cancer* 1991; 27: 81-2.
3. Pascual M, Perrin L, Giostra E, Schifer JA. Hepatitis C virus in patients with Cryoglobulinemia type II. *J infect dis.* 1990; 162: 569-70.
4. Ferri C. Mixed cryoglobulinemia. *Orphanet J Rare Dis.* 2008; 3: 25.
5. Meltzer M, Franklin EC, Elias K, McCluskey RT, Cooper N. Cryoglobulinemia. A clinical and laboratory study. II. Cryoglobulins with rheumatoid factor activity. *Am J Med.* 1966; 40: 837-56.
6. Dammacco F, Sansonno D, Piccoli C, Racanelli V, D'Amore FP, Lauletta G. The lymphoid system in hepatitis C virus infection: autoimmunity, mixed cryoglobulinemia, and Overt B-cell malignancy. *Semin liver dis.* 2000; 20: 143-57.
7. Monti G, Galli M, Invernizzi F, et al. Cryoglobulinaemias: a multi-centre study of the early clinical and laboratory manifestations of primary and secondary disease. *QJM* 1995; 88: 115-26.
8. Zignego AL, Macchia D, Monti M, et al. Infection of peripheral mononuclear blood cells by hepatitis C virus. *J hepatol.* 1992; 15: 382-6.
9. Ferri C, Monti M, La Civita L, et al. Infection of peripheral blood mononuclear cells by hepatitis C virus in mixed cryoglobulinemia. *Blood.* 1993; 82: 3701-4.
10. Ferri C, Sebastiani M, Giuggioli D, et al. Mixed cryoglobulinemia: demographic, clinical, and serological features, and survival in 231 patients. *Semin arthritis rheum.* 2004; 33: 355-74.
11. Ferri C, Antonelli A, Mascia MT, et al. HCV-related autoimmune and neoplastic disorders: the HCV syndrome. *Dig Liver Dis.* 2007; 39 (Suppl. 1): S13-21.
12. Zignego AL, Wojcik GL, Cacoub P, et al. Genome-wide association study of hepatitis C virus- and cryoglobulin-related vasculitis. *Genes Immun.* 2014; 15: 500-5.
13. Gragnani L, Piluso A, Giannini C, et al. Genetic determinants in hepatitis C virus-associated mixed cryoglobulinemia: role of polymorphic variants of BAFF promoter and Fcγ receptors. *Arthritis Rheum.* 2011; 63: 1446-51.
14. Gragnani L, Fognani E, Piluso A, Zignego AL. Hepatitis C virus-related mixed cryoglobulinemia: is genetics to blame? *World J Gastroenterol.* 2013; 19: 8910-5.
15. Piluso A, Giannini C, Fognani E, et al. Value of IL28B genotyping in patients with HCV-related mixed cryoglobulinemia: results of a large, prospective study. *J Viral Hepat.* 2013; 20: e107-14.
16. Ferri C, Sebastiani M, Saadoun D, Cacoub P. Cryoglobulinemia and hepatitis C virus. In, JWJ Bijlma, ed. *EULAR compendium on rheumatic diseases, 2012. Chapter 42; London: BMJ Publishing Group Ltd, 2012; pp 1042-1071*
17. Ramos-Casals M, Loustaud-Ratti V, De Vita S, et al. Sjogren syndrome associated with hepatitis C virus: a multicenter analysis of 137 cases. *Medicine.* 2005; 84: 81–9.
18. Antonelli A, Ferri C, Ferrari SM, Colaci M, Sansonno D, Fallahi P. Endocrine manifestations of hepatitis C virus infection. *Nat Clin Pract Endocrinol Metab* 2009; 5: 26-34.

19. Ferri C, Bertozzi MA, Zignego AL. Erectile dysfunction and hepatitis C virus infection. *JAMA*. 2002; 288: 698-9.
20. Fargion S, Piperno A, Cappellini et al. Hepatitis C virus and porphyria cutanea tarda: evidence of a strong association. *Hepatology*; 1992; 16: 1322-6.
21. Buskila D. Hepatitis C-associated arthritis. *Current Opinion in Rheumatology*. 2000; 12: 295-9.
22. Fadda P, La Civita L, Zignego AL, Ferri C. Hepatitis C virus infection and arthritis. A clinico-serological investigation of arthritis in patients with or without cryoglobulinemic syndrome. *Reumatismo*. 2002; 54: 316-23.
23. Vitali C. Immunopathologic differences of Sjögren's versus sicca syndrome in HCV and HIV infection. *Arthritis Res Ther*. 2011; 13: 233.
24. Zignego AL, Gragnani L, Piluso A, et al. Virus-driven autoimmunity and lymphoproliferation: the example of HCV infection. *Expert Rev Clin Immunol*. 2015; 11: 15-31.
25. Zignego AL, Ferri C, Giannelli F, et al. Prevalence of BCL-2 rearrangement in hepatitis C virus-related mixed cryoglobulinemia with or without complicating B-cell lymphoma. *Annals of internal medicine*. 2002; 137: 571-80.
26. Casato M, Mecucci C, Agnello V, et al. Regression of lymphoproliferative disorder after treatment for hepatitis C virus infection in a patient with partial trisomy 3, Bcl-2 overexpression, and type II cryoglobulinemia. *Blood*. 2002; 99: 2259-61.
27. Pileri P, Uematsu Y, Campagnoli S, et al. Binding of hepatitis C virus to CD81. *Science*. 1998; 282: 938-41
28. De Re V, Caggiari L, Simula MP, et al. Role of the HLA class II: HCV-related disorders. *Annals of the New York Academy of Sciences*. 2007; 1107: 308-18.
29. Zignego AL, Giannini C, Ferri C. Hepatitis C virus-related lymphoproliferative disorders: an overview. *World J Gastroenterol*. 2007; 13: 2467-78.
30. Agnello V, Zhang QX, Abel G, Knight GB. The association of hepatitis C virus infection with monoclonal rheumatoid factors bearing the WA cross-idiotypic: implications for the etiopathogenesis and therapy of mixed cryoglobulinemia. *Clin Exp Rheumatol*. 1995; 13 Suppl 13: S101-4.
31. Knight GB, Gao L, Gragnani L, et al. Detection of WA B cells in hepatitis C virus infection: a potential prognostic marker for cryoglobulinemic vasculitis and B cell malignancies. *Arthritis Rheum*. 2010; 62: 2152-9.
32. Sansonno D, Lauletta G, De Re V, et al. Intrahepatic B cell clonal expansions and extrahepatic manifestations of chronic HCV infection. *Eur J Immunol*. 2004; 34: 126-36.
33. Ferri C, Monti M, La Civita L, et al. Infection of peripheral blood mononuclear cells by hepatitis C virus in mixed cryoglobulinemia. *Blood*. 1993; 82: 3701-4.
34. Galli M, Zehender G, Monti G, et al. Hepatitis C virus RNA in the bone marrow of patients with mixed cryoglobulinemia and in subjects with noncryoglobulinemic chronic hepatitis type C. *J Infect Dis*. 1995; 171: 672-5.
35. Nakai M, Seya T, Matsumoto M, Shimotohno K, Sakamoto N, Aly HH. The J6JFH1 strain of hepatitis C virus infects human B-cells with low replication efficacy. *Viral Immunol*. 2014; 27: 285-94.
36. Giannini C, Brechot C. Hepatitis C virus biology. *Cell Death Differ*. 2003; 10 Suppl 1: S27-38.
37. Alisi A, Giannini C, Spaziani A, et al. Hepatitis C virus core protein enhances B lymphocyte proliferation. *Dig Liver Dis*. 2007 Sep;39 Suppl 1:S72-5.
38. Hernandez-Gea V, Toffanin S, Friedman SL, Llovet JM. Role of the microenvironment in the pathogenesis and treatment of hepatocellular carcinoma *Gastroenterology* 2013; 144: 512-27

39. Flores A, Marrero JA. Emerging trends in hepatocellular carcinoma: focus on diagnosis and therapeutics. *Clin Med Insights Oncol.* 2014; 8: 71-6.
40. Colombo M. Hepatitis C virus and hepatocellular carcinoma. *Baillieres Best Practice & Research Clinical Gastroenterology.* 1999; 13: 519-28.
41. Antonelli A, Ferri C, Fallahi P. Thyroid cancer in patients with hepatitis C infection. *JAMA.* 1999; 281: 1588.
42. Antonelli A, Ferri C, Fallahi P, et al. Thyroid Cancer in HCV-Related Chronic Hepatitis Patients: A Case-Control Study. *Thyroid.* 2007; 17: 447-51.
43. Antonelli A, Ferri C, Fallahi P, Nesti C, Zignego AL, Maccheroni M. Thyroid cancer in HCV-related mixed cryoglobulinemia patients. *Clin Exp Rheumatol* 2002; 20: 693-6.
44. Peveling-Oberhag J, Arcaini L, Hansmann ML, Zeuzem S. Hepatitis C-associated B-cell non-Hodgkin lymphomas. Epidemiology, molecular signature and clinical management. *J Hepatol.* 2013; 59:169-77.
45. Forghieri F, Luppi M, Barozzi P, Maffei R, Potenza L, Narni F, Marasca R. Pathogenetic mechanisms of hepatitis C virus-induced B-cell lymphomagenesis. *Clin Dev Immunol.* 2012; 2012: 807351.
46. Marcucci F, Mele A. Hepatitis viruses and non-Hodgkin lymphoma: epidemiology, mechanisms of tumorigenesis, and therapeutic opportunities. *Blood.* 2011; 117: 1792-8.
47. Hartridge-Lambert SK, Stein EM, Markowitz AJ, Portlock CS. Hepatitis C and non-Hodgkin lymphoma: the clinical perspective. *Hepatology* 2012; 55: 634-41.
48. Fognani E, Giannini C, Piluso A, et al. Role of microRNA profile modifications in hepatitis C virus-related mixed cryoglobulinemia. *PLoS One.* 2013; 8: e62965.
49. Peveling-Oberhag J, Arcaini L, Hansmann ML, Zeuzem S. Hepatitis C-associated B-cell non-Hodgkin lymphomas. Epidemiology, molecular signature and clinical management. *J Hepatol.* 2013; 59: 169-77.
50. Gagnani L, Fognani E, Piluso A, Zignego AL. Hepatitis C-associated B-cell non-Hodgkin lymphomas: the emerging role of miRNA-26b. *J Hepatol.* 2013; 59: 1362-3.
51. Ferri C, La Civita L, Longombardo G, Zignego AL, Pasero G. Mixed cryoglobulinaemia: a cross-road between autoimmune and lymphoproliferative disorders. *Lupus.* 1998; 7: 275-9
52. Pietrogrande M, De Vita S, Zignego AL, et al. Recommendations for the management of mixed cryoglobulinemia syndrome in hepatitis C virus-infected patients. *Autoimmun Rev.* 2011; 10: 444-54.
53. Ferri C, Sebastiani M, Antonelli A, et al. Current treatment of hepatitis C-associated rheumatic diseases. *Arthritis Res Ther.* 2012; 14: 215.
54. Su FH, Wu CS, Sung FC, et al. Chronic hepatitis C virus infection is associated with the development of rheumatoid arthritis: a nationwide population-based study in taiwan. *PLoS One.* 2014. 21; 9[11]:e113579.
55. Patel R, Mikuls TR, Richards JS, Kerr G, Cannon GW, Baker JF. Disease characteristics and treatment patterns in veterans with rheumatoid arthritis and concomitant hepatitis C infection. *Arthritis Care Res.* 2015; 67: 467-74.
56. Conway R, Doran MF, O'Shea FD, Crowley B, Cunnane G. The impact of hepatitis screening on diagnosis and treatment in rheumatoid arthritis. *Clin Rheumatol.* 2014; 33: 1823-7.
57. Riccio A, Tarantino G. Hepatitis C virus-related arthritis and rheumatoid arthritis: could they be different aspects of the same disease? *Int J Immunopathol Pharmacol.* 2012; 25: 293-6.

58. Aletaha D, Neogi T, Silman AJ, et al. 2010 rheumatoid arthritis classification criteria: an American College of Rheumatology/European League Against Rheumatism collaborative initiative. *Arthritis Rheum* 2010; 62: 2569–81
59. Guennoc X, Narbonne V, Jousse-Joulin S, Devauchelle-Pensec V, Dougados M, Daurès JP, Saraux A. Is screening for hepatitis B and hepatitis C useful in patients with recent-onset polyarthritis? The ESPOIR cohort study. *J Rheumatol*. 2009; 36: 1407-13.
60. Liu FC, Chao YC, Hou TY, C et al. Usefulness of anti-CCP antibodies in patients with hepatitis C virus infection with or without arthritis, rheumatoid factor, or cryoglobulinemia. *Clin Rheumatol*. 2008; 27: 463-7.
61. Tarantino G, Riccio A, Spanò A, et al. HCV infection and chronic arthritis: Does viral replication matter? *Hepatol Res*. 2006; 35: 238-41.
62. Rosner I, Rozenbaum M, Toubi E, Kessel A, Naschitz JE, Zuckerman E. The case for hepatitis C arthritis. *Semin Arthritis Rheum*. 2004; 33: 375-87
63. Ferri C, Govoni M, Calabrese L. The A, B, Cs of viral hepatitis in the biologic era. *Curr Opin Rheumatol* 2010; 22:443-450.
64. Urraro T, Gragnani L, Piluso A, et al. Combined treatment with antiviral therapy and rituximab in patients with mixed cryoglobulinemia: review of the literature and report of a case using direct antiviral agents-based anti-hepatitis C virus therapy. *Case Reports Immunol*. 2015; 2015: 816424.
65. Ferri C, Cacoub P, Mazzaro C, et al. Treatment with rituximab in patients with mixed cryoglobulinemia syndrome: Results of multicenter cohort study and review of the literature. *Autoimmun Rev*. 2011; 11: 48-55.
66. De Vita S, Quartuccio L, Isola M, et al. A randomized controlled trial of rituximab for the treatment of severe cryoglobulinemic vasculitis. *Arthritis Rheum* 2012; 64: 843-53.
67. Dammacco F, Tucci FA, Lauletta G, et al. Pegylated interferon-alpha, ribavirin, and rituximab combined therapy of hepatitis C virus-related mixed cryoglobulinemia: a long-term study. *Blood* 2010; 116: 343-53.
68. Fattovich G, Giustina G, Favarato S, Ruol A. A survey of adverse events in 11,241 patients with chronic viral hepatitis treated with alfa interferon. *J Hepatol* 1996; 24: 38-47.
69. Garcia-Buey L, Garcia-Monzon C, Rodriguez S, et al. Latent autoimmune hepatitis triggered during interferon therapy in patients with chronic hepatitis C. *Gastroenterology* 1995; 108: 1770-7.
70. Cacoub P, Lidove O, Maisonneuve T, et al. Interferon-alpha and ribavirin treatment in patients with hepatitis C virus-related systemic vasculitis. *Arthritis Rheum*. 2002; 46: 3317-26.
71. Dammacco F, Tucci FA, Lauletta G, et al. Pegylated interferon-alpha, ribavirin, and rituximab combined therapy of hepatitis C virus-related mixed cryoglobulinemia: a long-term study. *Blood* 2010; 116: 343-53.
72. Lidove O, Cacoub P, Hausfater P, et al. Cryoglobulinemia and hepatitis C: worsening of peripheral neuropathy after interferon alpha treatment. *Gastroenterol Clin Biol* 1999, 23: 403-406.
73. Boonyapisit K, Katirji B. Severe exacerbation of hepatitis C-associated vasculitic neuropathy following treatment with interferon alpha: a case report and literature review. *Muscle Nerve*. 2002; 25: 909-13.
74. La Civita L, Zignego AL, Lombardini F, et al. Exacerbation of peripheral neuropathy during alpha-interferon therapy in a patient with mixed cryoglobulinemia and hepatitis B virus infection. *J Rheumatol*. 1996; 23: 1641-3

75. Harrington PR, Fleischer R, Connelly SM, Lewis LL, Murray J. Ribavirin reduces absolute lymphocyte counts in hepatitis C virus infected patients treated with interferon-free direct-acting antiviral regimens. *Clin Infect Dis*. 2015; pii: civ419.
76. Araz F, Durand CM, Gürakar A. New modalities in the treatment of HCV in pre and post - transplantation setting. *Turk J Gastroenterol*. 2015; 26: 204-213.
77. Herzer K, Papadopoulos-Köhn A, Walker A, et al. Daclatasvir, Simeprevir and Ribavirin as a Promising Interferon-Free Triple Regimen for HCV Recurrence after Liver Transplant. *Digestion*. 2015; 91: 326-33.
78. Toussirot E, Le Huede G, Mougin C, Balblanc JC, Bettinger D, Wendling D. Presence of hepatitis C virus RNA in the salivary glands of patients with Sjogren's syndrome and hepatitis C virus infection. *J Rheumatol* 2002, 29: 2382-5.
79. Vitali C. Immunopathologic differences of Sjögren's syndrome versus sicca syndrome in HCV and HIV infection. *Arthritis Res Ther*. 2011; 13: 233
80. Ioannidis JPA, Vassiliou VA, Moutsopoulos HM. Long term risk of mortality and lymphoproliferative disease and predictive classification of primary Sjögren's syndrome. *Arthritis Rheum*. 2002; 46: 741-7.
81. Villareal DT, Murphy WA, Teitelbaum SL, Arens MQ, Whyte MP. Painful diffuse osteosclerosis after intravenous drug abuse. *Am J Med*; 1992, 93:371-381.
82. Manganelli P, Giuliani N, Fietta P, et al. OPG/RANKL system imbalance in a case of hepatitis C associated osteosclerosis: the pathogenic key? *Clinical Rheum* 2005, 24: 296-300.
83. Javier RM, de Vernejoul MC, Afi f N, Kuntz JL, Sibilia J: Skeletal recovery from hepatitis C-associated osteosclerosis (HCAO) following antiviral treatment. *Joint Bone Spine* 2011, 78: 409-11.
84. Epperla N, McKiernan FE. An uncommon cause of acquired osteosclerosis in adults: hepatitis C-associated osteosclerosis. *Skeletal Radiol*. 2014; 43: 1313-8.
85. Hataya Y, Komatsu Y, Chusho H, Kirishima T, Shintani H, Morimoto T. A case of hepatitis C-associated osteosclerosis with xanthogranulomatous cholecystitis. *Intern Med*. 2011; 50: 1703-8.
86. Pelazas-González R, González-Reimers E, Alemán-Valls MR, et al. Bone alterations in hepatitis C virus infected patients. *Eur J Intern Med*. 2013; 24: 92-6.
87. Serraino C, Melchio R, Silvestri A, Borretta V, Pomero F, Fenoglio L. Hepatitis C-associated osteosclerosis: a new case with long-term follow-up and a review of the literature. *Intern Med*. 2015; 54: 777-83.
88. Lormeau C, Falgarone G, Roulot D, Boissier MC. Rheumatologic manifestations of chronic hepatitis C infection. *Joint Bone Spine*. 2006; 73: 633-8.
89. Ito H, Ito H, Nagano M, Nakano S, Shigeyoshi Y, Kusaka H. In situ identification of hepatitis C virus RNA in muscle. *Neurology* 2005; 64: 1073-5.
90. Kozanoglu E, Canataroglu A, Abayli B, Colakoglu S, Goncu K. Fibromyalgia syndrome in patients with hepatitis C infection. *Rheumatol Int* 2003; 23: 248-51.
91. Narvaez J, Nolla JM, Valverde-Garciala J. Lack of association of fibromyalgia with hepatitis C virus infection. *J Rheumatol* 2005; 32: 1118-21.
92. Fiore G, Giacobazzo F, Giacobazzo M. HCV and dermatomyositis: report of 5 cases of dermatomyositis in patients with HCV infection. *Riv Eur Sci Med Farmacol*. 1996; 18: 197-201.
93. Saadoun D, Terrier B, Semoun O, et al. Hepatitis C virus-associated polyarteritis nodosa. *Arthritis Care Res* 2011; 63: 427-35.

94. Ramos-Casals M, Muñoz S, Medina F, et al. Systemic autoimmune diseases in patients with hepatitis C virus infection: characterization of 1020 cases (The HISPAMEC Registry). *J Rheumatol*. 2009; 36: 1442-8
95. Sharma A, Sharma K. Hepatotropic viral infection associated systemic vasculitides-hepatitis B virus associated polyarteritis nodosa and hepatitis C virus associated cryoglobulinemic vasculitis. *J Clin Exp Hepatol*. 2013; 3: 204-12.
96. Antonelli A, Ferri C, Fallahi P, et al. Alpha-chemokine CXCL10 and beta-chemokine CCL2 serum levels in patients with hepatitis C-associated cryoglobulinemia in the presence or absence of autoimmune thyroiditis. *Metabolism*. 2008; 57:1270-1277.
97. Antonelli A, Fallahi P, Ferrari SM, et al. Serum Th1 (CXCL10) and Th2 (CCL2) chemokine levels in children with newly diagnosed Type 1 diabetes: a longitudinal study. *Diabet Med*. 2008; 25:1349-1353.
98. Ferri C, Antonelli A, Mascia MT, et al. B-cells and mixed cryoglobulinemia. *Autoimmun Rev*. 2007; 7:114-120.
99. Antonelli A, Ferri C, Fallahi P, et al. Thyroid disorders in chronic hepatitis C virus infection. *Thyroid*. 2006; 16:563-572.
100. Antonelli A, Ferri C, Fallahi P, et al. Hepatitis C virus infection: evidence for an association with type 2 diabetes. *Diabetes Care*. 2005; 28:2548-2550.
101. Antonelli A, Ferri C, Ferrari SM, Colaci M, Fallahi P. Immunopathogenesis of HCV-related endocrine manifestations in chronic hepatitis and mixed cryoglobulinemia. *Autoimmun Rev*. 2008; 8:18-23.

Legend to Figures

Figure 1.

Schematic representation of the constellation of HCV-associated disorders. The strength of this association, based on literature data, is represented as the distance from the centre of the figure.

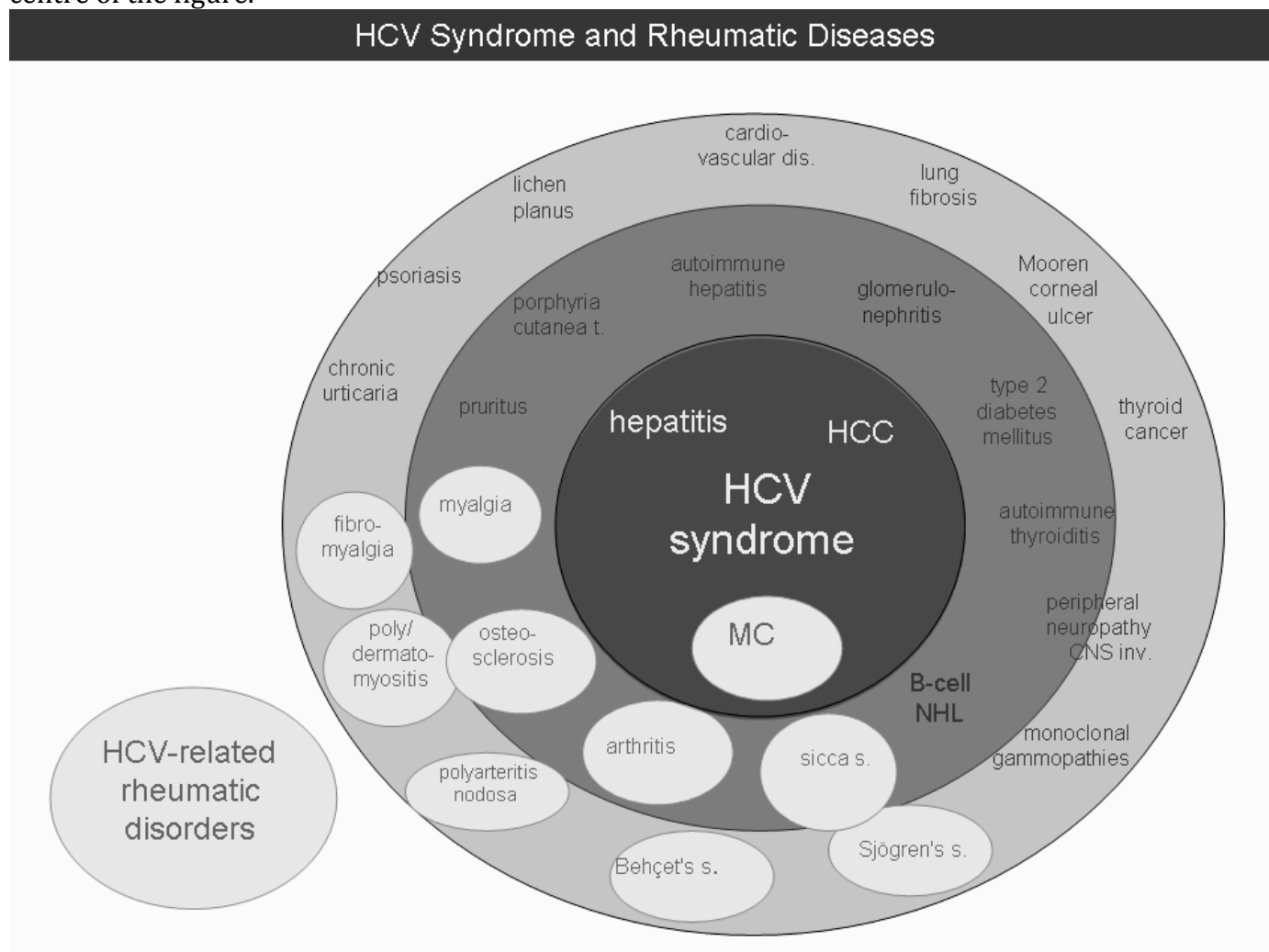

Figure 2.

Differential diagnosis of HCV-related rheumatic diseases.

HCV: hepatitis C virus; SS: Sjögren's syndrome; RF: rheumatoid factor; Cryo: cryoglobulins; anti-CCP: anti-cyclic citrullinated peptides antibodies; NHL: non-Hodgkin lymphoma.

Differential diagnosis of different HCV-related rheumatic diseases

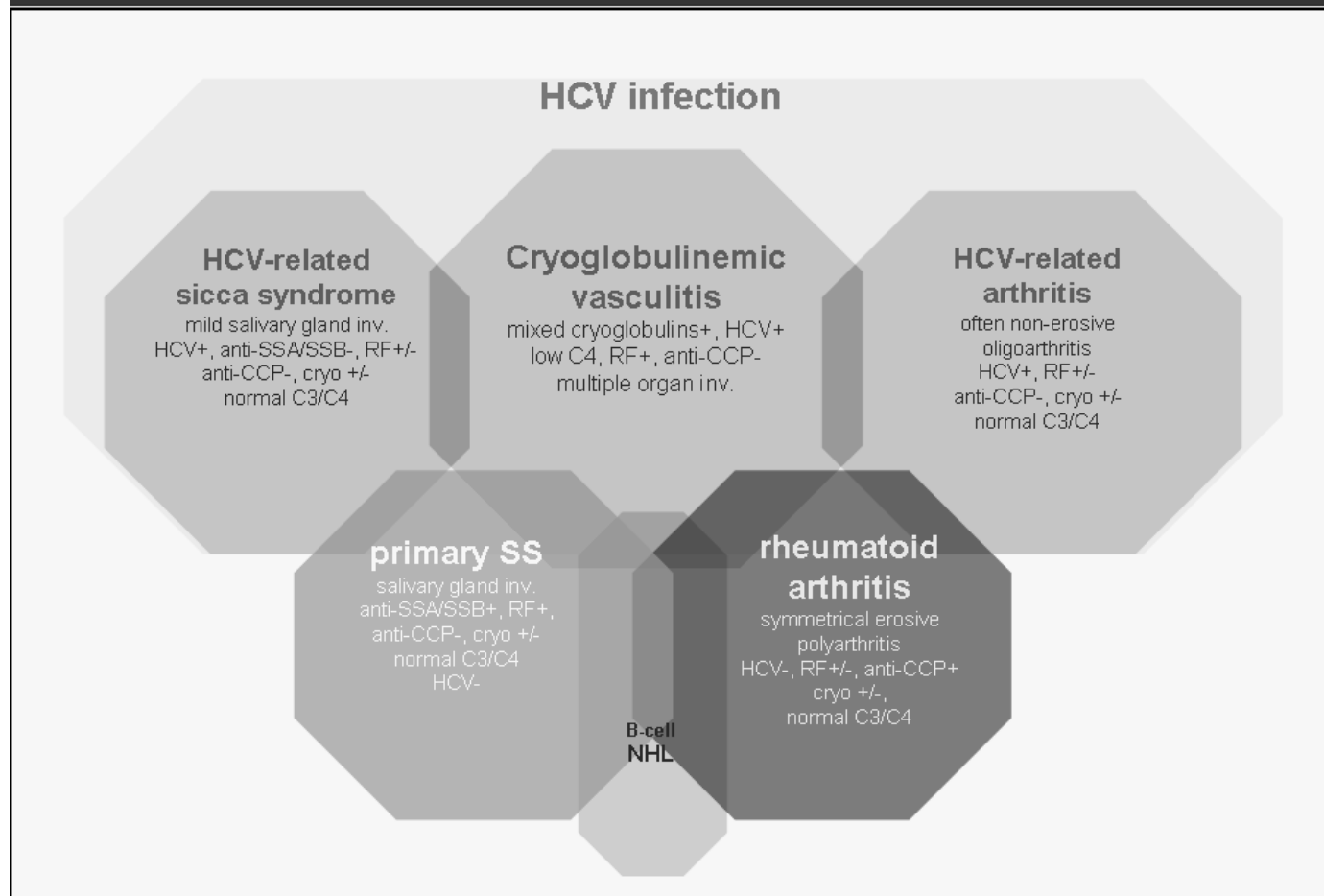

Figure 3.

Left: the etiopathogenetic cascade of HCV syndrome is a multifactorial and multistep process, which leads to different organ- and non-organ-specific autoimmune disorders, including cryoglobulinaemic vasculitis and B cell lymphomas (B-NHL).

Right: therapeutical guidelines for the HCV syndrome; we can adopt in part the therapeutical strategy used for MCs, which often encompasses the different clinical variants of HCV syndrome. This therapeutical approach is essentially based on three main levels of intervention: the etiological treatment by means of antiviral drugs directed at HCV eradication, the pathogenetic therapies with immunomodulating/antineoplastic drugs, and the pathogenetic/symptomatic therapies.

HCV: hepatitis C virus; IC, immune complexes; SS: sicca syndrome; PCT: porphyria cutanea tarda; LAC-diet: low-antigen-content diet; CPX: cyclophosphamide.

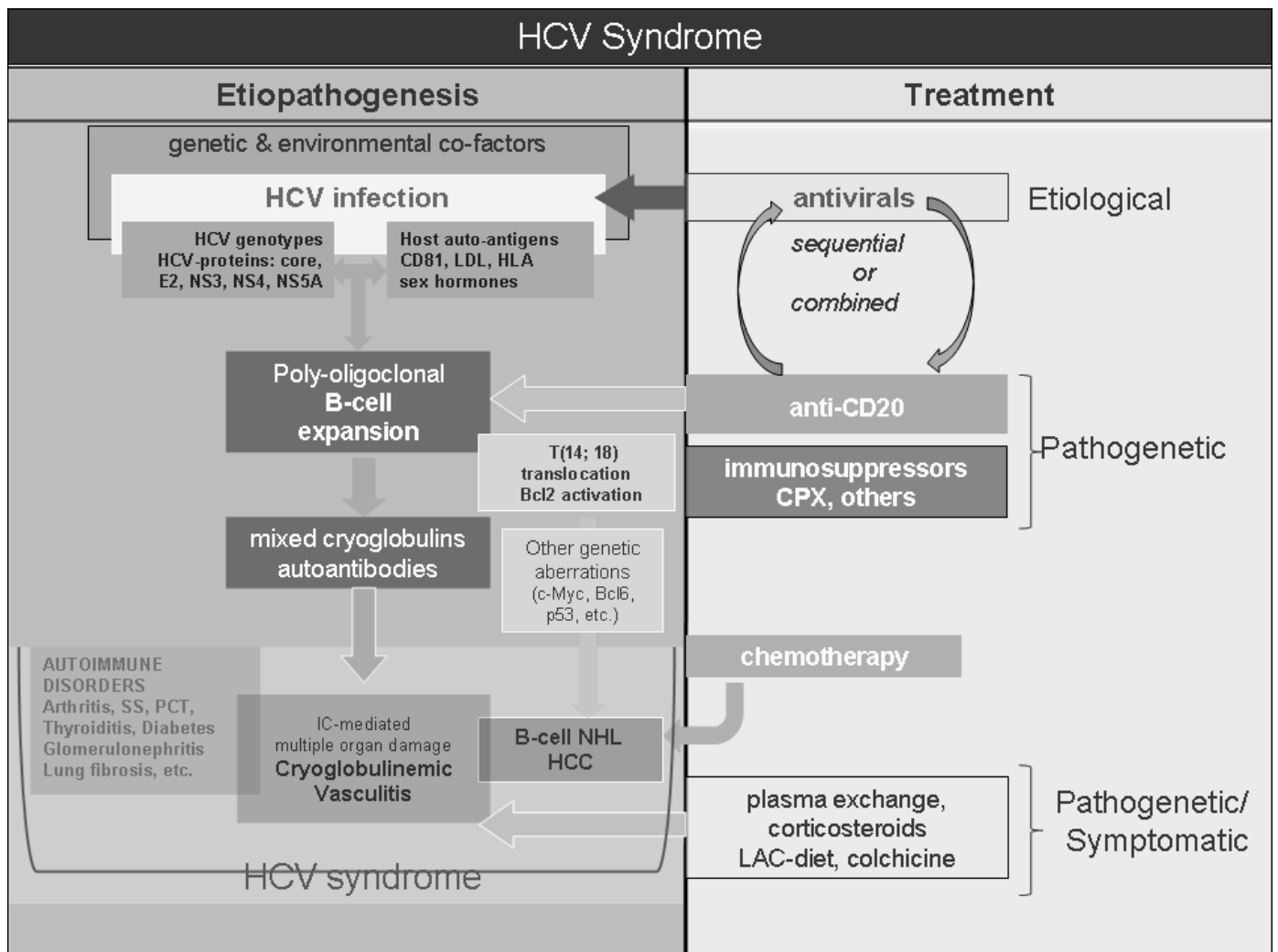

Figure 4.

Clinical assessment and therapeutic strategies of HCV-related arthritis.

HCV: hepatitis C virus; RA: rheumatoid arthritis; RF: rheumatoid factor; Cryo: cryoglobulins; MC: mixed cryoglobulinemia; anti-CCP: anti-cyclic citrullinated peptides antibodies; HCQ: hydroxychloroquine; DMARDs: disease modifying anti-rheumatic drugs.

Patient with chronic arthritis

HCV - Virology HCV +

Classical RA, others

HCV-positive arthritis

Clinico-serological assessment: *cryoglobulins, RF, anti-CCP, other auto-Ab, complement C3/C4, X-rays, etc.*

Comorbidity
RA & HCV infection

*Cryo-, normal C3/C4
RF+/-, anti-CCP +*

HCQ

Anti-TNF α

Anti-CD20

Low steroids

DMARDs

Antivirals

HCV-related
oligo-/polyarthritis

*cryo-, normal C3/C4
RF+/-, anti-CCP -*

HCQ, Low steroids

anti-CD20

DMARDs

Antivirals

MC syndrome

non-erosive oligoarthritis

Cryo+, low C4

RF+, anti-CCP -

Anti-CD20

Antivirals