

Open Access

RESEARCH ARTICLE

Volume 1 - Issue 1 | DOI: http://dx.doi.org/10.16966/jasr.104

Thoracic Ultrasound: A Method for the Work-Up in Dogs and Cats with Acute Dyspnea

Citi Simonetta^{1*}, Daddi Valentina², and Mannucci Tommaso¹

¹Department of Clinical Science, University of Pisa, Italy ²Practitioner, Livorno, Italy

*Corresponding author: Citi Simonetta, Dept Veterinary Science, University of Pisa, Via Livornese - 56122 San Piero a Grado, Pisa, Italy, E-mail: simonetta.citi@unipi.it

Received: 13 Oct, 2017 | Accepted: 22 Nov, 2017 | Published: 30 Nov, 2017

Citation: Simonetta C, Valentina D, Tommaso M (2017) Thoracic Ultrasound: A Method for the Work-Up in Dogs and Cats with Acute Dyspnea. J Anim Sci Res 1(1): dx.doi.org/10.16966/jasr.104

Copyright: © 2017 Simonetta C, et al. This is an open-access article distributed under the terms of the Creative Commons Attribution License, which permits unrestricted use, distribution, and reproduction in any medium, provided the original author and source are credited.

Abstract

Diagnosing pleuro-pulmonary diseases causing acute dyspnea is a daily challenge for radiologists working in intensive care units. Ultrasonography for non-cardiac intrathoracic structures has recently been used as a first responder's diagnostic method. The aim of this paper is to study the diagnostic accuracy of pleural and lung ultrasound (PLUS) exploiting the experience gained in the use of ultrasound along with X-rays performed on dogs and cats in emergency care. From January 2015 to December 2016 we considered 68 animals (50 dogs and 18 cats) with acute dyspnea, admitted to the "Mario Modenato" Teaching Hospital of the University of Pisa and subjected to thorax ultrasound and X-ray examination. We obtained the final diagnosis of diaphragmatic hernia (5 cases), pleural effusion (28), pneumothorax (6), lung consolidation (8), alveolar-interstitial syndrome (19), and tracheal rupture (2). Ultrasound diagnosis was carried out by directly visualizing the pathology in the case of a diaphragmatic hernia or pleural effusion, and by visualizing the artifacts that altered the physiologic ultrasound semeiotics, as in the case of pneumothorax, alveolar-interstitial syndrome by cardiogenic pulmonary edema, poisoning anticoagulants, acute respiratory distress syndrome (ARDS), pulmonary contusion and alveolar consolidation by aspiration pneumonia. The ultrasound allowed us to identify the disease and its location in most of the cases. The sensitivity and specificity were both 100% for pleural diseases and alveolar consolidation, 100% and between 87.5-95% for the alveolar-interstitial syndrome, respectively. The thoracic ultrasound examination is characterized by good sensitivity, rapid execution, and repeatability, a factor that make it an ideal tool for the management of patients with acute dyspnea; it allows to differentiate cardiogenic to non-cardiogenic edema. In addition, it could be used as an imaging method for clinical and therapeutic follow up of patients, and it reduces exposure to ionizing radiations.

Keywords: Thoracic Ultrasound; Pleuropulmonary Diseases; Acute Dyspnea; Dogs; Cats

Introduction

Diagnosis of pleuro-pulmonary diseases causing acute dyspnea is a daily challenge for radiologists working in intensive care units. Dyspnea is a very frequent clinical sign in patients with acute airway diseases. It can be attributed to many different causes and almost always requires stabilization and rapid hospitalization [1,2]. Differential diagnosis can be based on the results of the patient's medical history, clinical examination, laboratory tests and conventional radiology [3-5]. Traditionally, the first approach to dyspnea has been radiology in both lateral recumbencies, followed, when possible, by dorsoventral (DV) or ventrodorsal (VD) recumbency [5,6].

Ultrasound (US) of non-cardiac intrathoracic structures is still infrequently in veterinary medicine. Studying intrathoracic structures is hindered both by the air content of the lungs and by the bones of the rib cage which block the ultrasound beam and cause artifacts.

For many years such obstacles, along with the frequent use of traditional radiology and the increasing use of computed tomography (CT), have discouraged the development of imaging ultrasound techniques for the lungs [3].

Until the mid-1980s, ultrasound in human medicine was mainly used for the diagnosis of pleural effusion or lung masses that create an acoustic window [7,8]. Since the 1990s thorax ultrasounds have been exploited leading to the identification of physiological and pathological artifacts, which are located in the pleural space and the lung parenchyma [9].

In veterinary medicine, Lisciandro et al. in 2008 carried out a study on Thoracic Focused Assessment with Sonography for Trauma (TFAST), thorax ultrasound examinations performed in critically traumatized patients. TFAST can reveal pleural and pericardiac effusion, pneumothorax and diaphragmatic hernia, but does not take into account lung pathologies [10]. In 2014 Lisciandro et al. joined TFAST at the Veterinarian Bedside Lung Ultrasound Exam (VetBLUE) for the study of lung pathologies [11]. Thoracic ultrasound is now used as a

diagnostic method in patients with acute dyspnea in many intensive care units of human and veterinary medicine [1,6,10].

Pleural and pulmonary diseases can be identified with ultrasound by direct visualization of the lesion or by the identification of artifacts, which alter the physiological ultrasound semeiotics. There are three principle signs in PLUS: A-lines, lung sliding, and B-line.

A-lines are repetition artifacts that originate from the ultrasound beam meeting with a highly reflective surface caused by the physiological air lung content and are found in healthy patients. They appear as horizontal, parallel and hyperechoic lines that extend from the pleural line with regular intervals and tend to decrease their intensity with the depth of the scan [12,13,14] (Figure 1).

Lung sliding is a dynamic ultrasound sign, which can be observed on the pleural line and is generated by the sliding of the visceral pleura on the parietal pleura, during the patient's breathing actions. This movement suggests the physiological contact of the two pleural tissues [12-15]. B-lines are represented by hyperechoic lines starting from the pleural line and perpendicular to it, which move simultaneously with the patient's breathing and extend through the depth of the scan with the same intensity (Figure 2). These lines highlight the presence of an alveolar-interstitial syndrome, which can occur due to the presence of extra vascular water, as happens in pulmonary edema or an increase in thickness of the interstitium [9,16,17]. In human medicine, the number of B-lines increases with the severity of disease and consequently dyspnea and is directly related to signs of pulmonary congestion on a chest radiograph [18-20].

Other characteristic artifacts can be identified in presence of pulmonary thickenings or alveolar consolidation, defined as the presence of material or non-physiological tissue in air spaces with a tissue-like image.

- 1. The air bronchogram, which consists in hyperechoic pointed foci or lines, indicates the presence of air inside the bronchi.
- 2. The fluid bronchogram, shows the presence of liquid or cellular residual material in bronchi or bronchioles, which appear as tubular structures with hypoechoic content and hyperechoic walls.
- 3. The shred sign, which represents the lowest limit between a consolidated area and the remaining part of the healthy and ventilated lung; it can be identified as a hyperechoic irregular area that creates comet tail artifacts [14,21,22] (Figure 3).

The aim of this work is to describe the ultrasound findings of Pleuro-pulmonary diseases causing acute dyspnea and to assess the value of PLUS compared with thorax X-rays.

Materials and Methods

Study design

This was a prospective study in emergency patients. All the owners gave informed consent for the performance of the thorax ultrasound, which is routinely carried out in our department. The study protocol was reviewed and approved

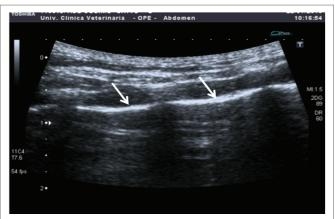

Figure 1: Ultrasound image of normal thoracic wall; hyperechoic line (arrows) corresponds to pleural line.

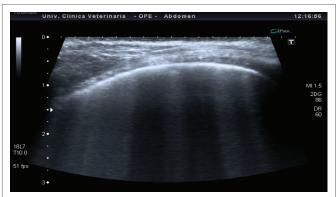

Figure 2: Thoracic wall; starting from the pleural line some hyperechoiclines (B-lines), due to ring down artefacts, are evident; pleura is regular and not thickened in a patient with cardiogenic pulmonary edema

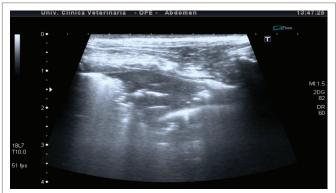

Figure 3: Shred sign image in a patient with pneumonia. It is possible to notice the peripheral pulmonary consolidation with irregular reverberation areas and central air bronchogram.



by the Institutional Welfare and Ethics Committee of the University of Pisa (permission number 33472/2016).

Patients

This observational study included 68 patients, dogs and cats, admitted for acute dyspnea to the Veterinary Teaching Hospital "Mario Modenato", Department of Veterinary Science, University of Pisa, during the period January 2015- December 2016. All dogs and cats were subjected to radiographic and ultrasound examination of the thorax; the imaging examinations were performed with no clinically relevant time delay and no additional medical interventions in between.

Study protocol

The evaluation of the X-rays and the execution of the ultrasound examinations were carried out independently by two radiologists (Citi S and Mannucci T), so that the physician assigned to the X-rays had no knowledge of the results of the ultrasound and vice versa. The X-ray was performed by a digital radiology system (Fuji Capsula) in right latero-lateral (rLL) recumbency or in several recumbencies (rLL, lLL, VD or DV) in accordance with the patient's clinical condition. The ultrasound investigations were performed using a linear probe 12 MHz and a microconvex probe 7.5 MHz (Toshiba Xario XG) both were used for each study.

Ultrasound images and videos were taken with the patient awake and manually restrained. The patient preparation involved only the application of alcohol and ultrasound gel on the thorax area. The patient was placed in right recumbency and then in left recumbency, if it's clinical condition allowed it. In cases of severe dyspnea, the examination was carried out in sternal recumbency or standing. In all cases, ultrasound included a longitudinal and transversal intercostal approach, moving the probe in a dorsoventral direction and then in a craniocaudal direction for both hemithoraces.

The ultrasound diagnosis was obtained through direct visualization of the pathology (diaphragmatic hernia and pleural effusion), or through the visualization of artifacts that altered the physiological ultrasound semeiotics, as in cases of pneumothorax, alveolar-interstitial syndrome and alveolar consolidation.

B-lines are identified rare (\leq 3 B-lines per hemithorax), numerous (>3 B-lines per hemithorax), confluent (multiple B-lines blended together per hemithorax), and with lung (B-lines totally merged) [13,14,23].

Data analysis

The sensitivity, specificity, positive predictive values (PPV) and diagnostic accuracy (DA) of PLUS were calculated using standard formulas.

Results

A total of 68 patients were included in this study: 50 dogs (73.5%) and 18 cats (26.5%). A variety of breeds was

represented in both populations (dogs and cats) and no significant prevalence among breeds was noticed. Twenty three dogs (47%) were medium-sized. The dog population divided into 31 males, 6 females and 13 sterilized females. The feline population consisted of 3 males, 7 neutered males, 1 female, and 7 sterilized females. Age ranged from 4 months to 21 years with a greater incidence of patients (67%) aged between 6 and 8 years. The radiological exam was carried out in three recumbencies rLL, ILL and VD or DV in 11 patients, two LL recumbencies in 48 patients and only in rLL recumbency in 9 patients.

The PLUS was performed in all patients on right and left hemithorax, with an examination time of less than 5 min.

The final diagnosis was diaphragmatic hernia in 5 patients, pleural effusion in 28, pneumothorax in 6, alveolar-interstitial syndrome in 19, alveolar consolidation in 8 and tracheal rupture in 2 [Table 1].

Ultrasound has highlighted pleural space disorders (diaphragmatic hernia, pleural effusion and pneumothorax) in all affected patients, demonstrating sensitivity, specificity, positive predictive value and diagnostic accuracy of 100%. Radiology was doubtful in 2 patients with unilateral diaphragmatic hernia. In some patients with pleural effusion, ultrasound has also led to the identification of the cause. In two subjects pleural nodular lesions were detected, attributable to primary neoplasia; in two cases millimetric subpleural lung nodules due to lung metastases were detected; in three patients with pyothorax, grass awns were identified.

Alveolar-interstitial syndrome was identified in 19 patients, for the presence of B-lines but with two different pleural patterns:

- 1. B-lines associated with regular and non-thickened pleura were detected by ultrasound in 11 patients: in 8/11 the cause of acute dyspneawas cardiogenic edema, and 3/11 had been poisoned by anticoagulants. All cardiogenic pulmonary edema cases showed bilateral B-lines, with white lung aspects in 2/8 and the others numerous or confluent B-lines. In 3 dogs poisoned by anticoagulants, the ultrasound showed a diffuse bilateral white lung mainly in the ventral portions. In these patients ultrasound revealed the presence of mild bilateral echogenic pleural effusion (haemothorax), not detected by X-ray.
- 2. B-lines associated with an irregular, thickened pleural line with subpleural consolidations were identified in eight patients: 4/8 had a final diagnosis of ARDS (Acute Respiratory Distress Syndrome) and 4/8 had a diagnosis of lung contusion (Figure 4). In ARDS the B-lines were diffuse and bilateral. In patients with lung contusion caused by trauma, the B-lines were confluent or merged only in the traumatized area and the other sectors were normal.



Table 1: Division of clinical cases in 6 categories based on final diagnosis, comparing radiological and ultrasound exams. Even additional ultrasound information is reported.

Pathologies	Cases	Radiological Diagnosis	Ultrasound Diagnosis	Additional Ultrasound Information	
Diaphragmatic Hernia	5	3 certain 1 uncertain 1 not seen	5	Herniated organs	
Pleural Effusion	28	28	28	Fluid echogenicity; Lesions not radiologically visible	
Pneumothorax	6	6	6	Lung point	
Interstitial-Alveolar Syndrome	 19: 8 cardiogenic edema; 4 ARDS; 4 lung contusion; 3 poisoning by anticoagulants 	19 (seen as alveolar pattern)	19 with 2 different patterns	Layers of pleural effusion seen in: 3cardiogenicoedema, 3 ARDS e 1 poisoning by anticoagulants	
Alveolar Consolidation	8 inspiration pneumonia	8	8	Shred sign; air bronchogram	
Tracheal Rupture	2	2	-	-	

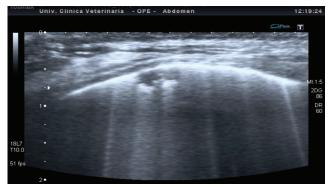

Figure 4: US detection of B-lines associated with irregular, thickened pleural line and sub-pleural consolidations in a patient with ARDS (compare with Figure 2).

Alveolar consolidation was revealed in eight patients and the final diagnosis was aspiration pneumonia in all subjects. Inspiration pneumonia appeared by ultrasound as an alveolar consolidation with pointed or linear dynamic air bronchogram and peripheral shred sign. The right middle lobe was involved in 7/8 cases, and the ventral portion of the cranial lobes in 4/8.

In two cats with tracheal rupture, ultrasound showed no alteration. The radiological suspect was confirmed by CT.

Sensitivity, specificity, positive predictive value and diagnostic accuracy of the lung ultrasound in alveolar-interstitial syndrome are shown in Table 2.

Discussion

The aim of this study was to evaluate the diagnostic accuracy of PLUS, performed by radiologists at the time of initial evaluation of acute dyspnea. An US evaluation was feasible in all patients, with a very short examination time (lower than 5 min). PLUS was performed immediately after the patient's initial evaluation to prevent the risk of obtaining a negative test like a consequence of appropriate treatment. Indeed B-lines, due to cardiogenic edema, are dynamic artifacts that can disappear rapidly after edema resolution [23].

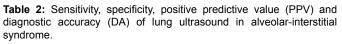

	Sensitivity	Specificity	PPV	DA
Cardiogenic edema	100%	95%	72.7%	95.5%
Anticoagulants Poisoning	100%	87.7%	27.2%	88.2%
ARDS	100%	93.7%	50%	94.1%
Lung Contusion	100%	93.7%	50%	94.1%

For diseases of the pleural space, especially for diaphragmatic hernia and pleural effusion, ultrasonography has a higher diagnostic accuracy than radiology, as already demonstrated in the literature [13,24,25]. In our cases of diaphragmatic hernia, radiographic images provided definitive diagnoses in 3/5 patients: one cat was differential diagnosis of torsion of the right middle lobe, and in another cat unilateral pleural effusion was misdiagnosed. In pleural effusion, ultrasound detected the sonographic appearance of the fluid; in some cases US also identified the underlying cause of effusion, for example pleural or lung neoplasia and foreign bodies.

In all pneumothoraxes, ultrasonography highlighted the absence of lung sliding. In human medicine, this can be detected with 100% sensitivity, 100% negative predictive value, but with specificity between 60 and 90% [15]. This is because the absence of sliding can also be found in some cases of pulmonary fibrosis, pleural adhesions, or atelectasis massive [15]. The specificity achieves 94% if the absence of lung sliding is associated with the absence of B-lines [15]. In all six cases of pneumothorax, the absence of both artifacts was found, showing a sensitivity and specificity of 100%.

All cases of alveolar interstitium syndrome were characterized by the presence of B-lines. In the human and veterinary literature, the presence of bilateral B-lines with smooth and non-thickened pleura is generally associated with cardiogenic pulmonary edema [18,19,23]. B-lines and irregular, thickened



and nuanced pleura are associated with the hyperacute phase of pulmonary contusion or non-cardiogenic pulmonary edema [25,26].

In the present study the PLUS has allowed to differentiate cardiogenic from non-cardiogenic edema in the 19 cases of alveolar interstitium syndrome. The presence of diffuse B-lines associated with regular pleural aspects had a sensitivity of 100% and a specificity of 95% for the diagnosis of cardiogenic dyspnea, with a positive predictive value of 72.7%. PLUS showed three false positive results for anticoagulant poisonings. B-lines associated with an irregular and thickened pleural aspect with the presence of subpleural thickening had a sensitivity of 100% and a specificity of 93.7% for the diagnosis of ARDS, with positive predictive value of 50%. PLUS showed 4 false positive results for final diagnosis of lung contusion.

The sensibility and sensitivity of PLUS for the detection of consolidation in critically ill patients have been reported in human medicine as 90% [22]. In the present study lung US showed, in identifying this abnormality, sensibility, sensitivity, positive predictive value and diagnostic accuracy of 100%. All eight cases presented a lobarconsolidation and were located in more than one region in three patients. Alveolar consolidation can result from several different pathologic conditions that include not only pneumonia but also ARDS, lung contusions, lung lobe torsion and some lobar neoplasia [13,14,27]. Finally, medical history and information obtained by clinical examination, radiology, and clinical and ultrasound follow up have been useful to get the final diagnosis of aspiration pneumonia.

US in cats with tracheal rupture did not provide any information, except for the absence of artefacts associated with lung or pleural diseases. In both cases reported in this study, the suspected diagnosis was confirmed by CT.

Thoracic radiology remains the primary diagnostic imaging method used in patients with acute dyspnea. The fast thoracic movements and the poor cooperation of the animal due to forced recumbence can lead to a poor quality radiogram. In critically ill patients three complete radiographic projections are difficult to be carried out. One or two recumbencies may be insufficient for an accurate diagnosis, especially without the projection VD/DV. The exposure to ionizing radiation both for the patient and for the operator is the other disadvantage of radiography, especially if several radiographic checks are needed over time.

In our study, PLUS proved to be an efficient, safe, feasible method. The highly diagnostic accuracy aided the diagnosis of pleuro-pulmonary diseases in acute dyspnoic patients. Finally, thoracic US are easily repeatable, allowing the patient to be closely monitored several times a day while in the intensive care unit. The real time ultrasound image evolves rapidly, and ultrasound can be used to monitor treatment responses during patient follow-up. The patients enrolled in this study with cardiogenic pulmonary edema were treated with diuretic

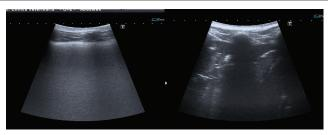

Figure 5: Anticoagulants intoxication in a dog; (left) day one, note the presence of confluents B-lines that provides white lung aspect. (right) day two, modification of the image with pulmonary consolidation and air bronchogram.

therapy and underwent a second ultrasound examination after a few hours. This showed a reduction of B-lines. The ultrasound examinations in cases of poisoning by anticoagulant and pulmonary contusion showed a temporal evolution over the following days with a change in the pulmonary consolidation associated with air bronchograms (Figure 5).

The absence of thoracic ultrasound findings in patients with acute dyspnea should address the clinician to focus on diseases localized to tracheobronchial tract.

In conclusion, thoracic ultrasound could be used at the intensive care unit for dogs and cats in dyspnea as supplementary information to the medical history, clinical examination and radiology in order to obtain as many details as possible.

References

- Cibinel GA, Casoli G, Elia F, Padoan M, Pivetta E, et al. (2012) Diagnostic accuracy and reproducibility of pleural and lung ultrasound in discriminating cardiogenic causes of acute dyspnea in the emergencydepartment. Intern Emerg Med 7: 65-70.
- Vitturi N, Soattin M, Allemand E, Simoni F, Realdi G (2011) Thoracic ultrasonography: A new method for the work-up of patients with dyspnea. J Ultrasound 14: 147-151.
- Cardinale L, Volpicelli G, Binello F, Garofalo G, Priola SM, et al. (2009) Clinical application of lung ultrasound in patients with acute dyspnea: differential diagnoses between cardiogenic and pulmonary causes. Radiol Med114: 1053-1064.
- 4. Rempell JS, Noble VE (2011) Using lung ultrasound to differentiate patients in acute dyspnea in the prehospital emergency setting. Crit Care 15: 161-162.
- Gargani L, Fontana M, Sicari R, Picano E (2010) Differential diagnosis of dyspnea: the incremental value of lung ultrasound. Recenti Prog Med 101: 78-82.
- Xirouchaki N, Magkanas E, Vaporidi K, Kondili E, Plakati M, et al. (2011) Lung ultrasound in critically ill patients: comparison with bedside chest radiography. Intensive Care Med 37: 1488-1493.
- Joyner CR Jr, Herman RJ, Reid JM (1967) Reflected ultrasound in the detection and localization of pleural effusion. JAMA 200: 399-402.
- 8. Yang PC, Luh KT, Sheu JC, Kuo SH, Yang SP (1985) Peripheral pulmonary lesions: ultrasonography and ultrasonically guided aspiration biopsy. Radiology 155:451-456.

- Lichtenstein D, MézièreG, Biderman P, GepnerA, Barré O (1997) The comet-tail artifact. An ultrasound sign of alveolar-interstitial syndrome. Am J Respir Crit Care Med 156: 1640-1646.
- Lisciandro GR, Lagutchik MS, Mann KA, Fosgate GT, Tiller EG, et al. (2008) Evaluation of a thoracic focused assessment with sonography for trauma (TFAST) protocol to detect pneumothorax and concurrent thoracic injury in 145 traumatized dogs. J Vet Emerg Crit Care 18: 258-269.
- 11. Lisciandro GR, Fosgate GT, Fulton RM (2014) Frequency and number of ultrasound lung rockets (B-lines) using a regionally based lung ultrasound examination named vet BLUE (Veterinary Bedside Lung Ultrasound Exam) in dogs with radiographically normal lung findings. Vet Radiol Ultrasound 55: 315-322.
- Spattini G (2012) Ecografia dell'apparato respiratorio. In: De Lorenzi D (eds) Malattie dell'apparato respiratorio nel cane e nel gatto. 1st edition, Elsevier, Milano 41-43.
- 13. Lisciandro GR (2013) Focused ultrasound techniques for the small animal practitioner.1st edition, John Wiley & Sons.
- 14. Soldati G, Copetti R (2012) Ecografia Toracica. 2nd edition, C.G Edizioni Medico Scientifiche, Torino 296.
- Lichtenstein D, Mézière G, Lascols N, Biderman P, Courret JP, et al. (2005) Ultrasound diagnosis of occult pneumothorax. Crit Care Med 33: 1231-1238.
- 16. Lichtenstein D (2009) Lung ultrasound in acute respiratory failure an introduction to the BLUE-protocol. Minerva Anestesiol 75: 313-317.
- Jambrik Z, Monti S, Coppola V, Agricola E, Mottola G, et al. (2004) Usefulness of ultrasound lung comets as a non radiologic sign of extra vascular lung water. Am J Cardiol 93: 1265-1270.

- Gargani L (2011) Lung ultrasound: a new tool for the cardiologist. Cardiovasc Ultrasound 9: 6-12.
- 19. Soldati G, Copetti R, Gargani L (2007) Lungsonography for the cardiologist. G Ital Cardio(Rome) I8: 139-147.
- Frassi F, Gargani L, Gligorova S, Ciampi Q, Mottola G, et al. (2007) Clinical and echocardiographic determinants of ultrasound lung comets. Eur J Echocardiogr 8: 474-479.
- Hecht S (2008) Thorax. In: Penninck D, D'Anjou MA. Atlas of small animal ultrasonography. 1th edition, Blackwell publishing 119-150.
- 22. Lichtenstein D, Mézière G, Seitz J (2009) The dynamic air bronchogram. A lung ultrasound sign of alveolar consolidation ruling out atelectasis. Chest 135: 1421-1425.
- Vezzosi T, Mannucci T, Pistoresi A, Toma F, Tognetti R, et al. (2017) Assessment of Lung Ultrasound B-Lines in Dogs with Different Stages of Chronic Valvular Heart Disease. J Vet Intern Med 31: 700-704.
- 24. Koeing SJ, Narasimhan M, Mayo PH (2011) Thoracic ultrasonography for the pulmonary specialist. Chest 140: 1332-1341.
- 25. Lichtenstein D, Goldstein I, Mourgeon E, Cluzel P, Grenier P, et al. (2004) Comparative diagnostic performances of auscultation, chest radiography, and lung ultrasonography in acute respiratory distress syndrome. Anesthesiology 100: 9-15.
- 26. Bachmann M, Waldrop JE (2012) Noncardiogenic pulmonary edema. Compend Contin Educ Vet 34: E1.
- Volpicelli G, Elbarbary M, Blaivas M, Lichtenstein DA, Mathis G, et al. (2012) International evidence-based recommendations for point-of-care lung ultrasound. Intensive Care Med 38: 577-591.